



PRACTICAL HISTOLOGY 1 - FIRST COURSE

LAB -6- Types of Tissues under Microscope

Sawa University

جامعة ساوة الاهلية

College of health and medical techniques

كلية التقنيات الصحية والطبية

Department of Medical Laboratories

قسم تقنيات المختبرات الطبية

First stage

المرحلة الاولى

محاضرة رقم 6

الجانب العملي

Lecture No. 1

Practical

تدريسي المادة : م.م هبه صاحب صادق

Aims of lecture :-

- 1- Examining the microscopic structure
- 2- Understanding the function
- 3- Aiding in diagnosis and treatment
- 4- Diagnosing diseases

Types of Tissues under Microscope



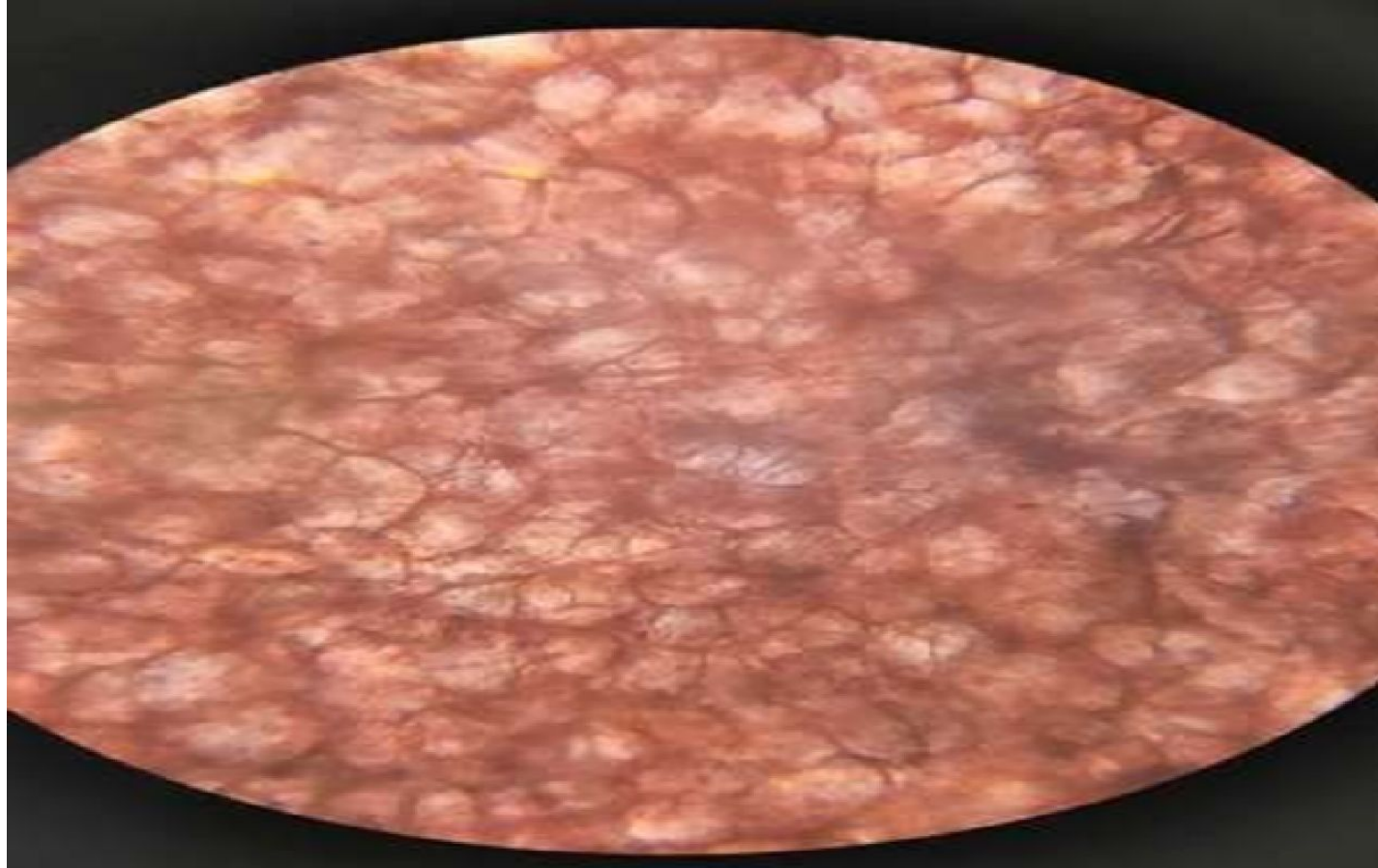

Simple squamous epithelium



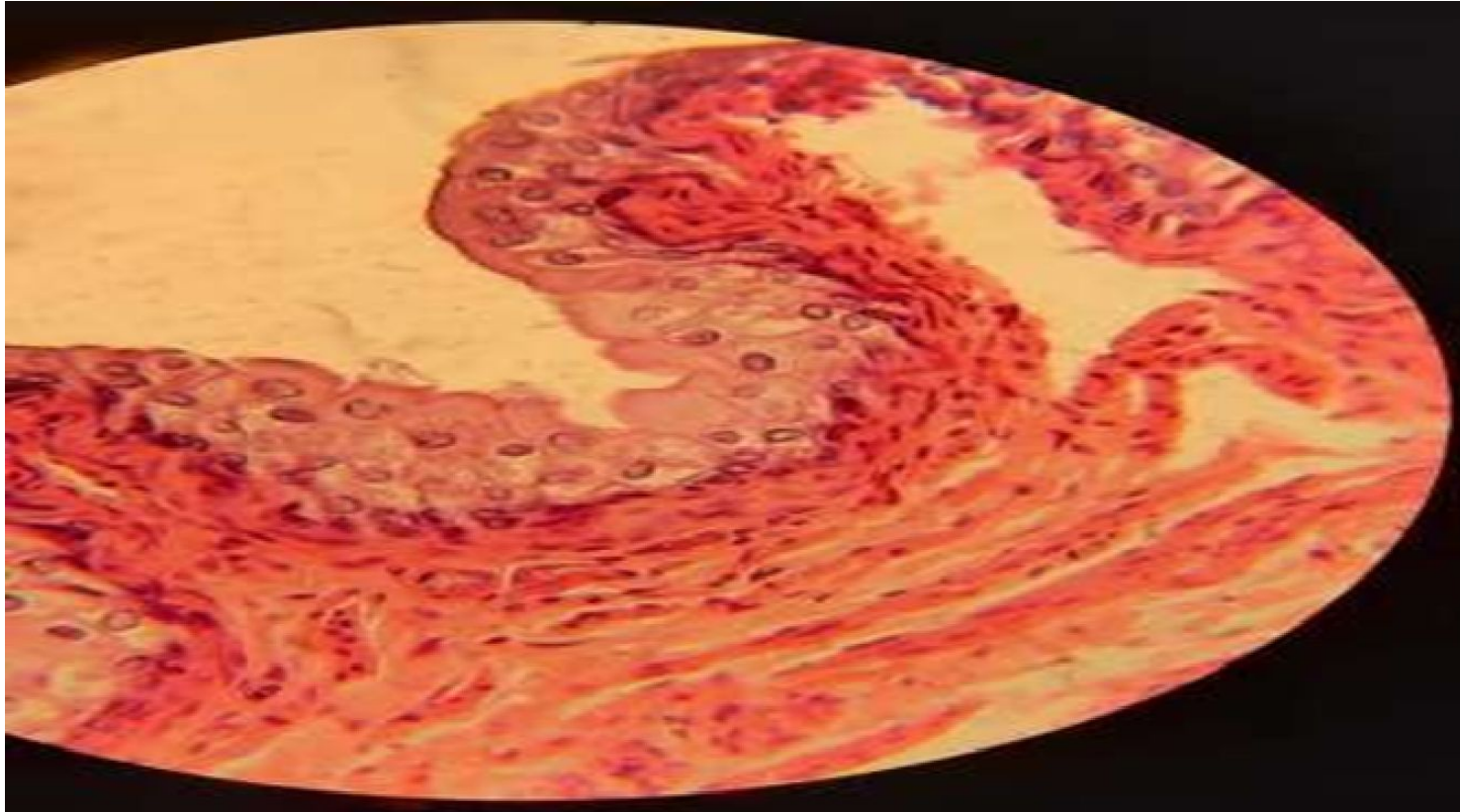

Transitional epithelium



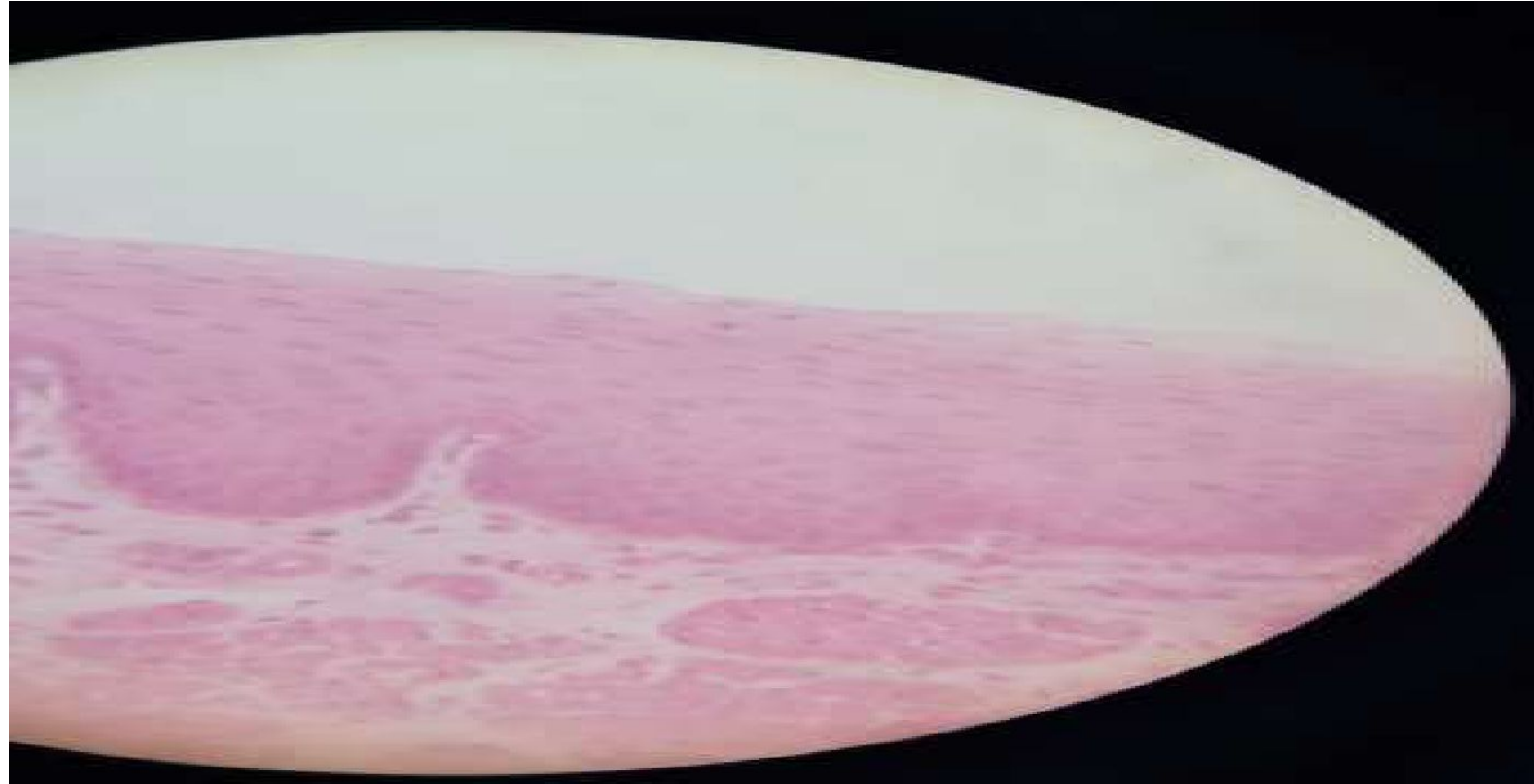

Stratified squamous epithelium



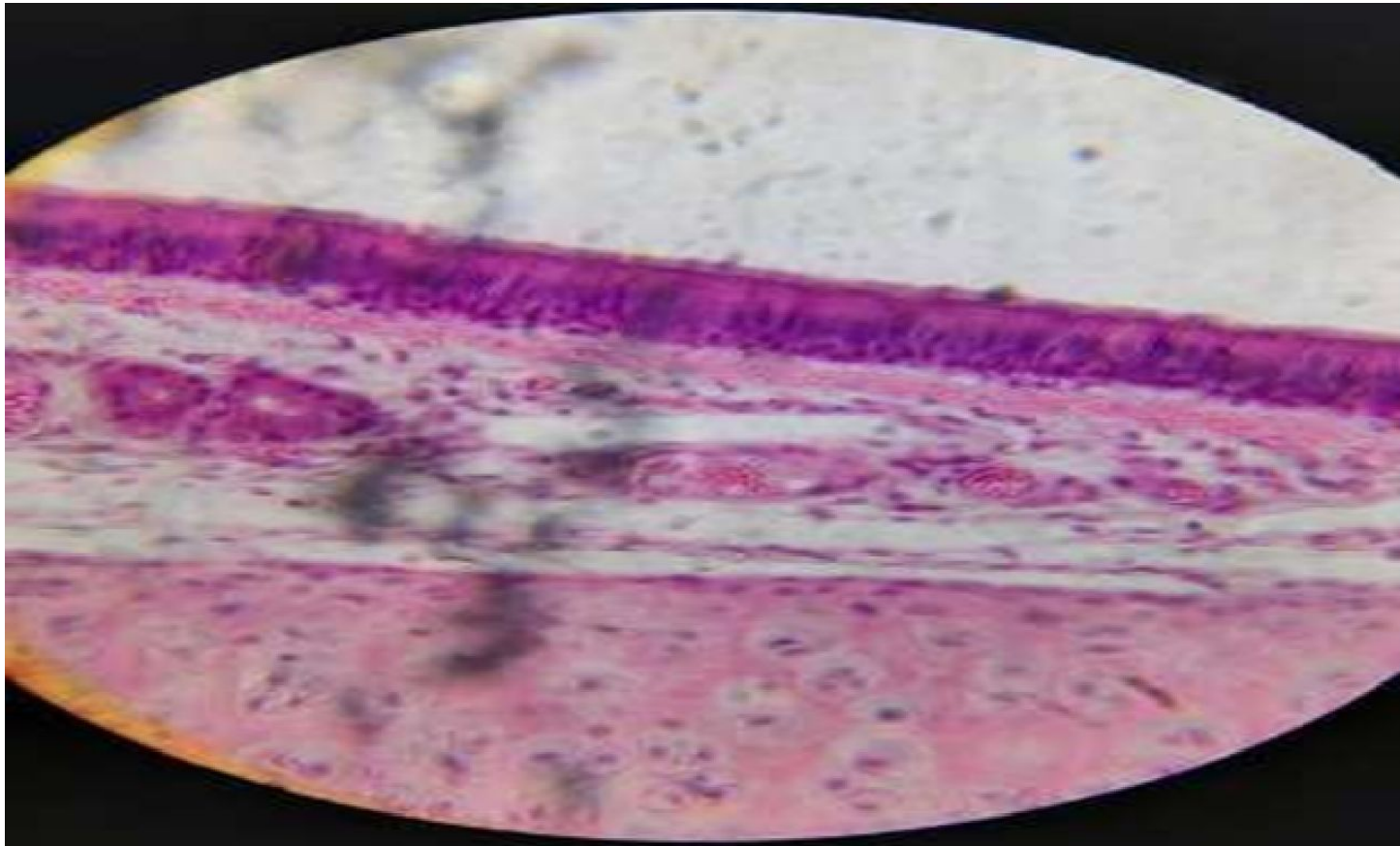

ciliated pseudo stratified Columna epithelium



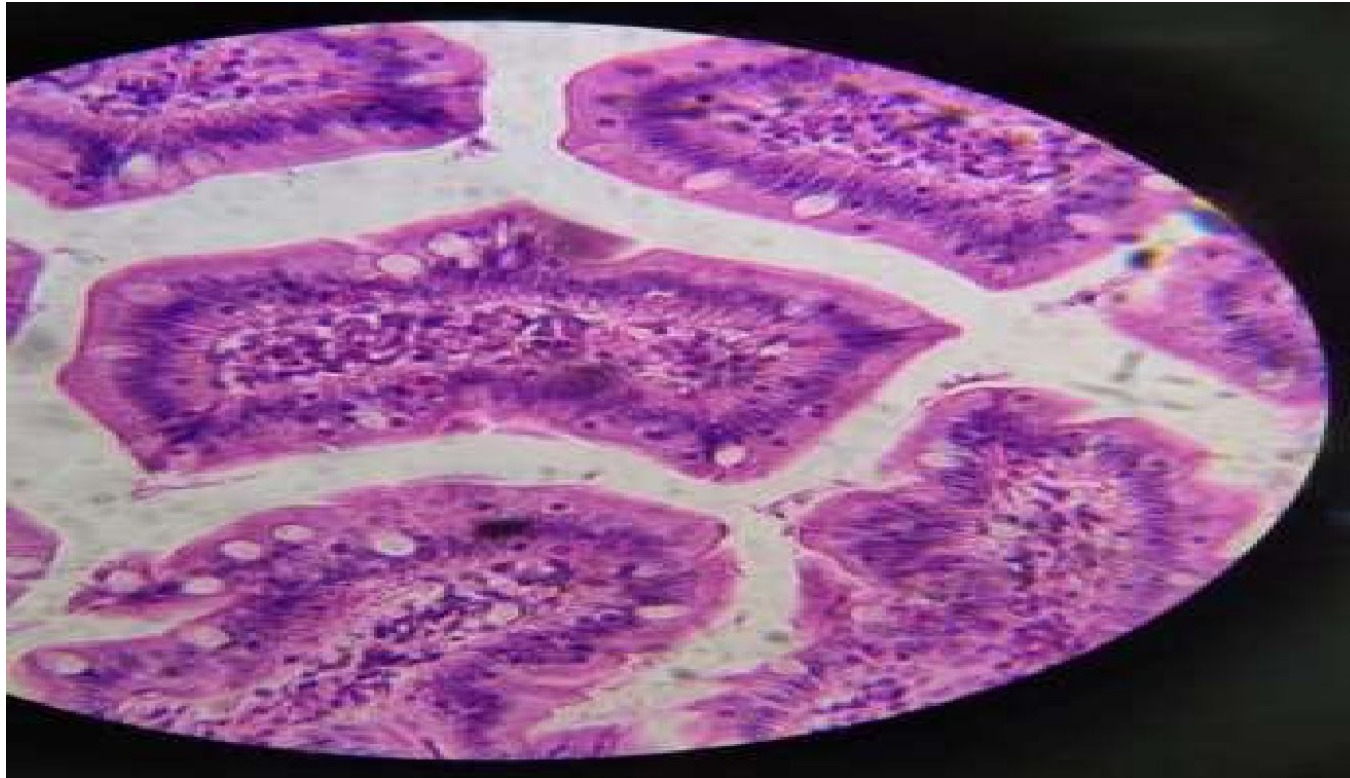

Simple columnar epithelium



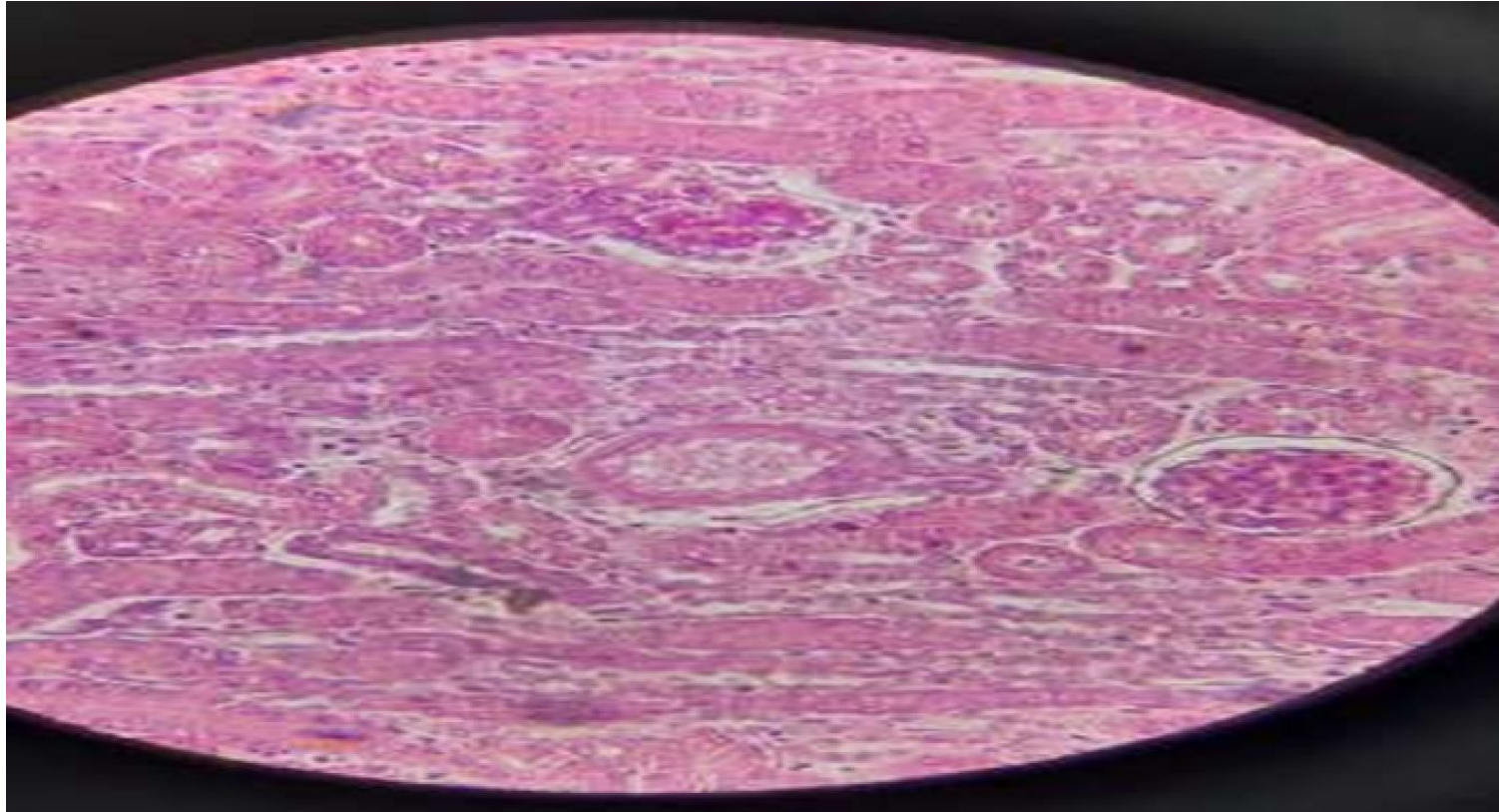

Simple cuboidal epithelium



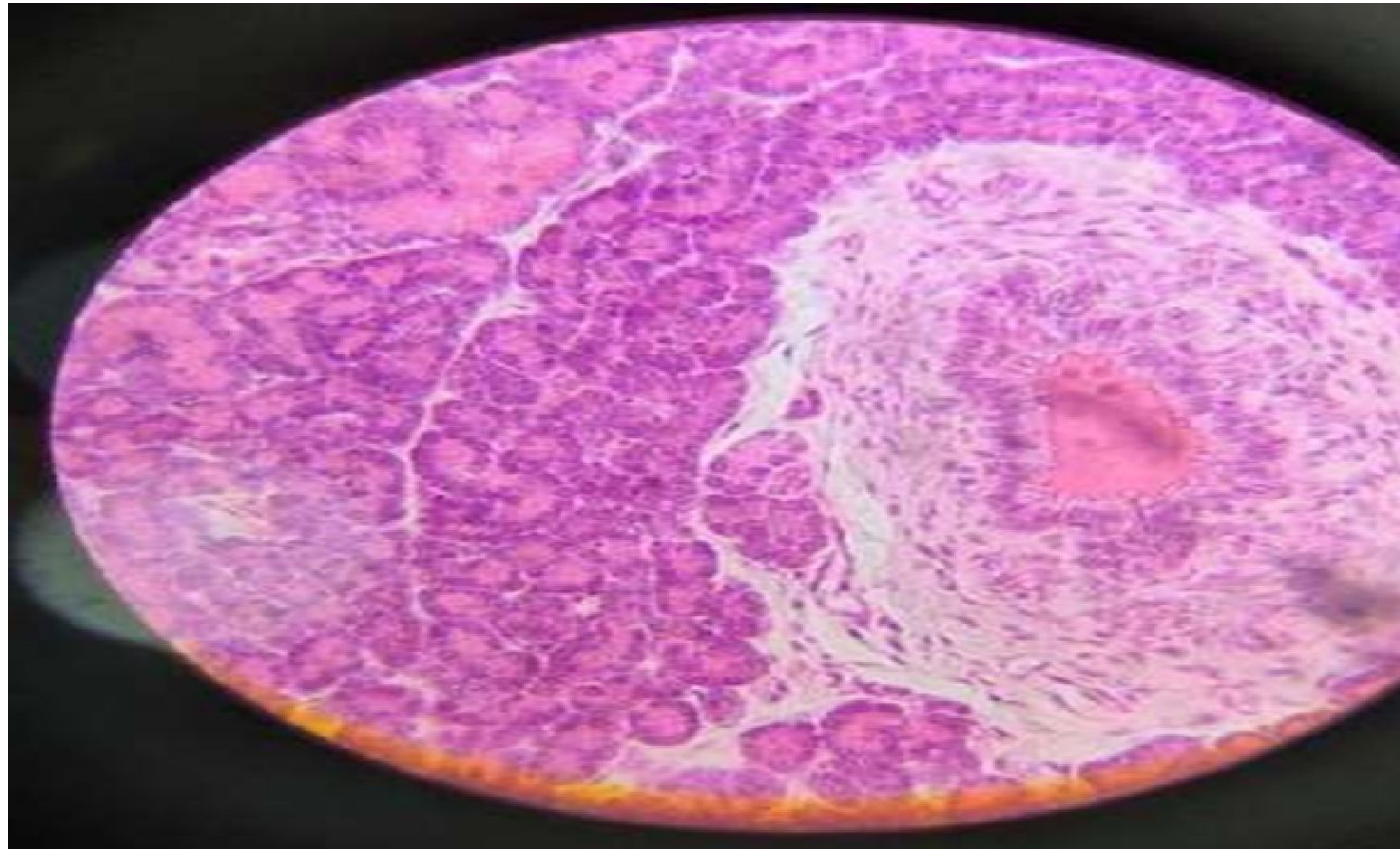

Glandular epithelium



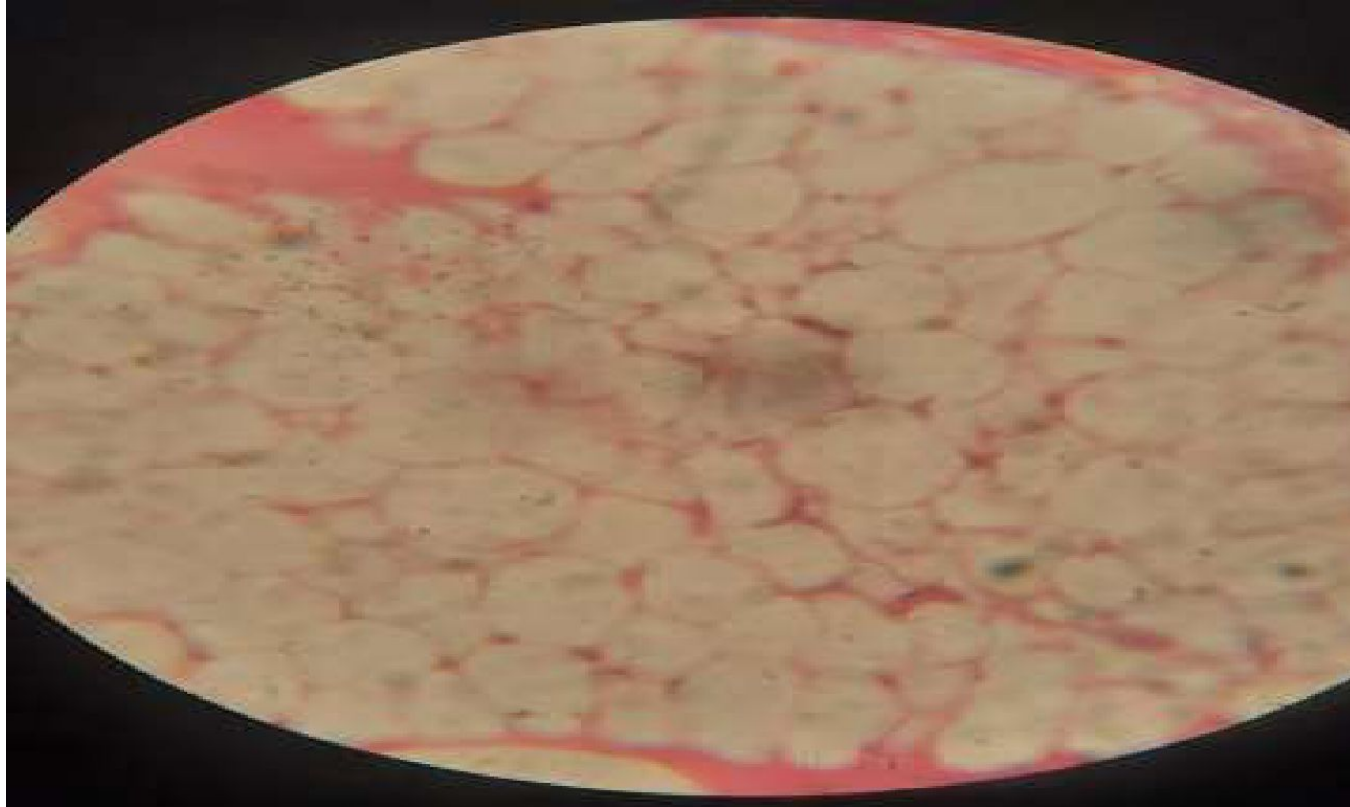

Adipose tissue



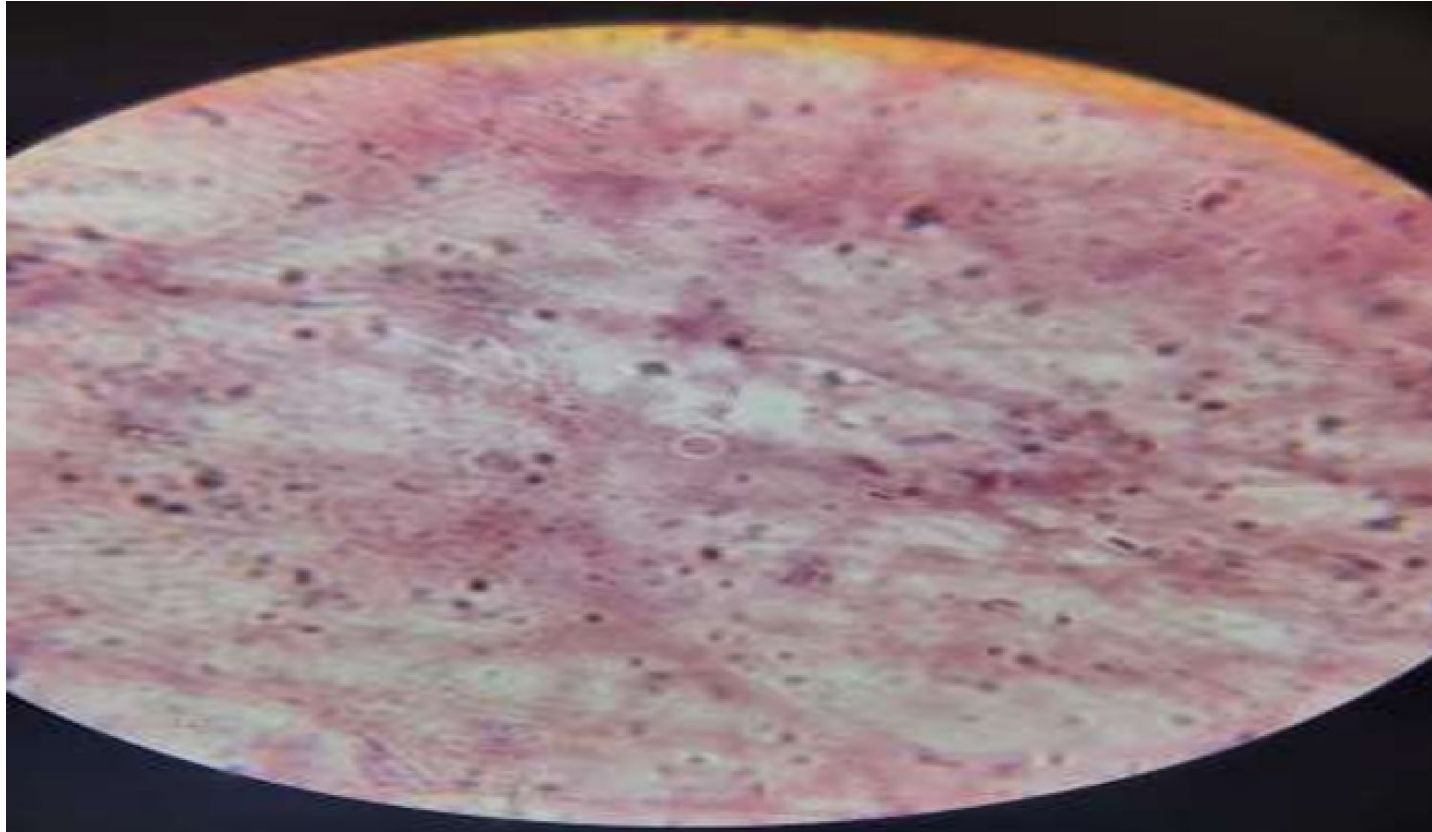

Loose connective tissue



Dense connective tissue



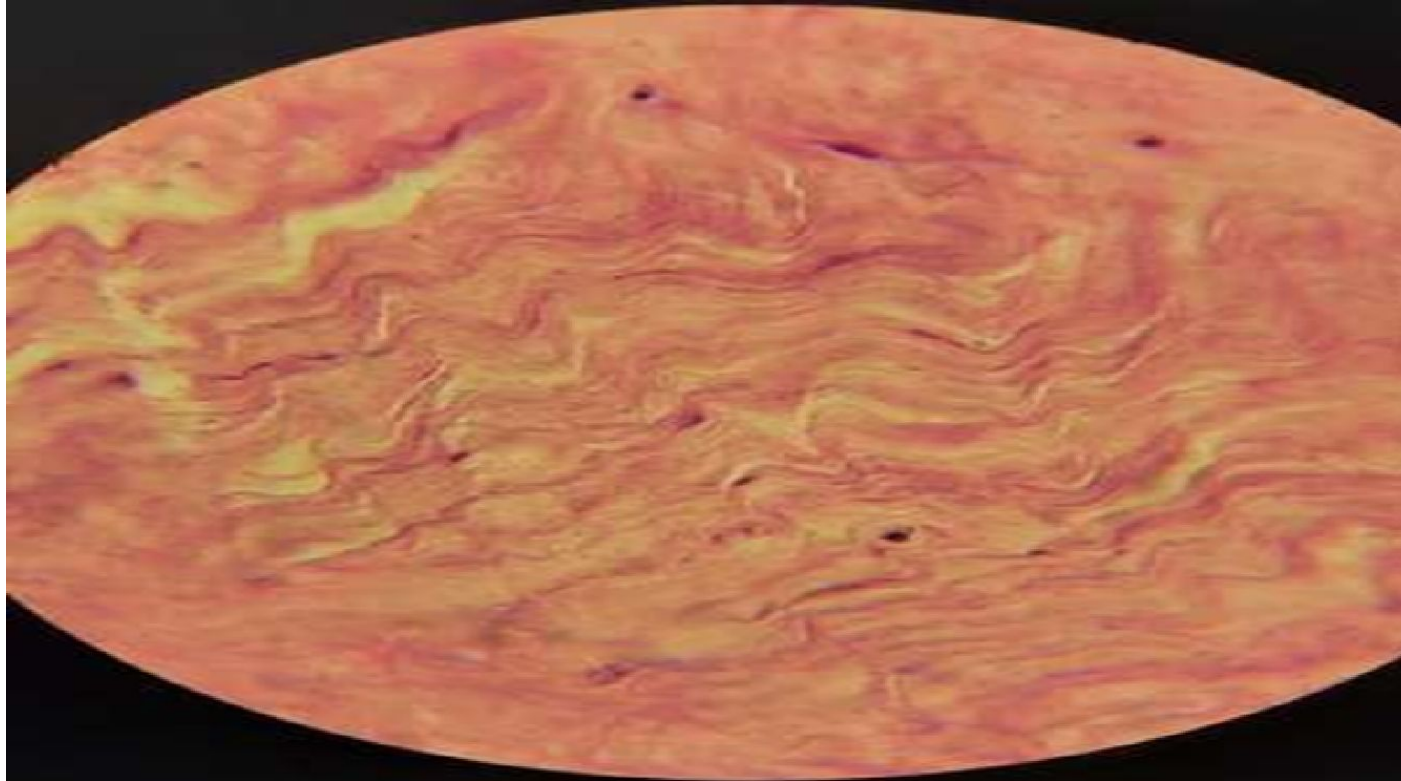

Fibro cartilage



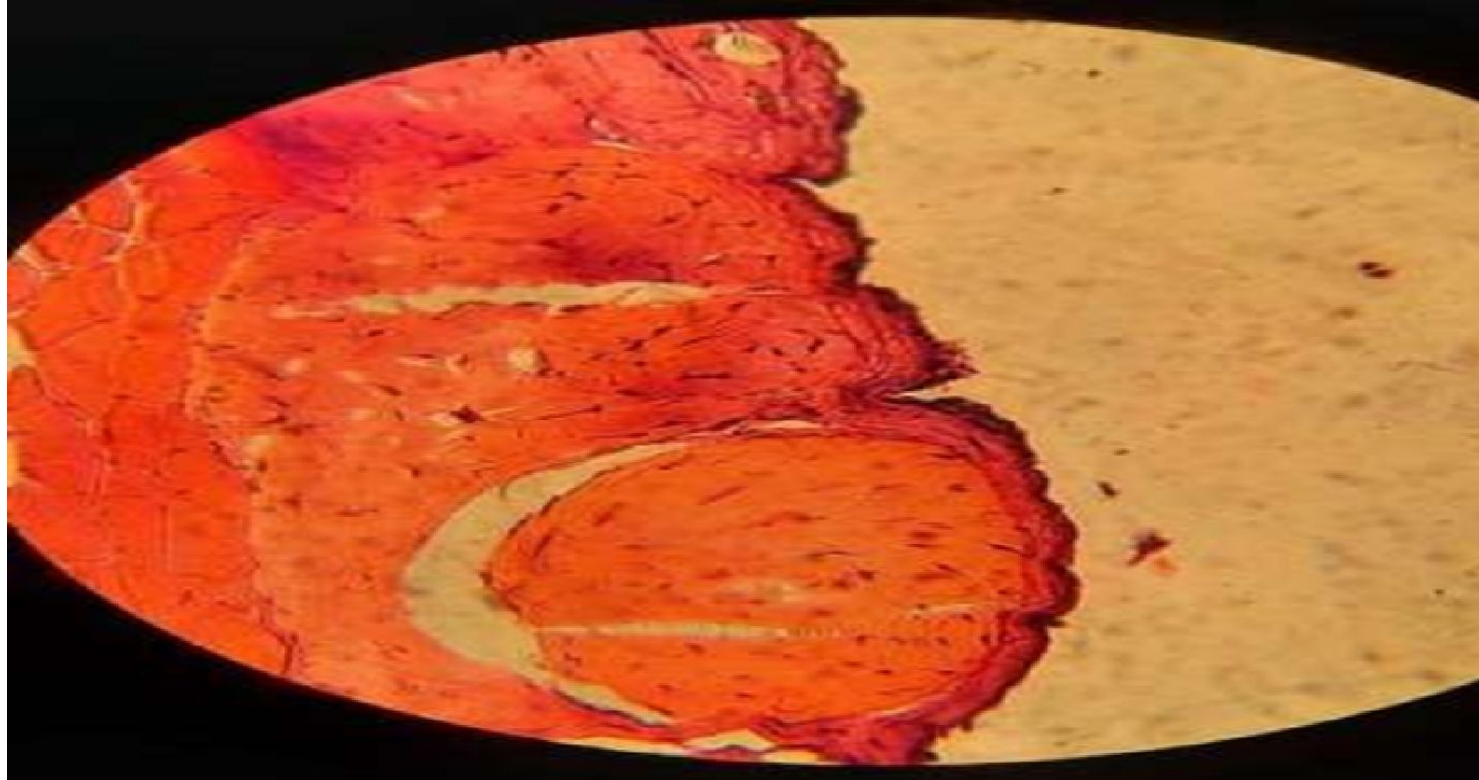

Decalcified bone



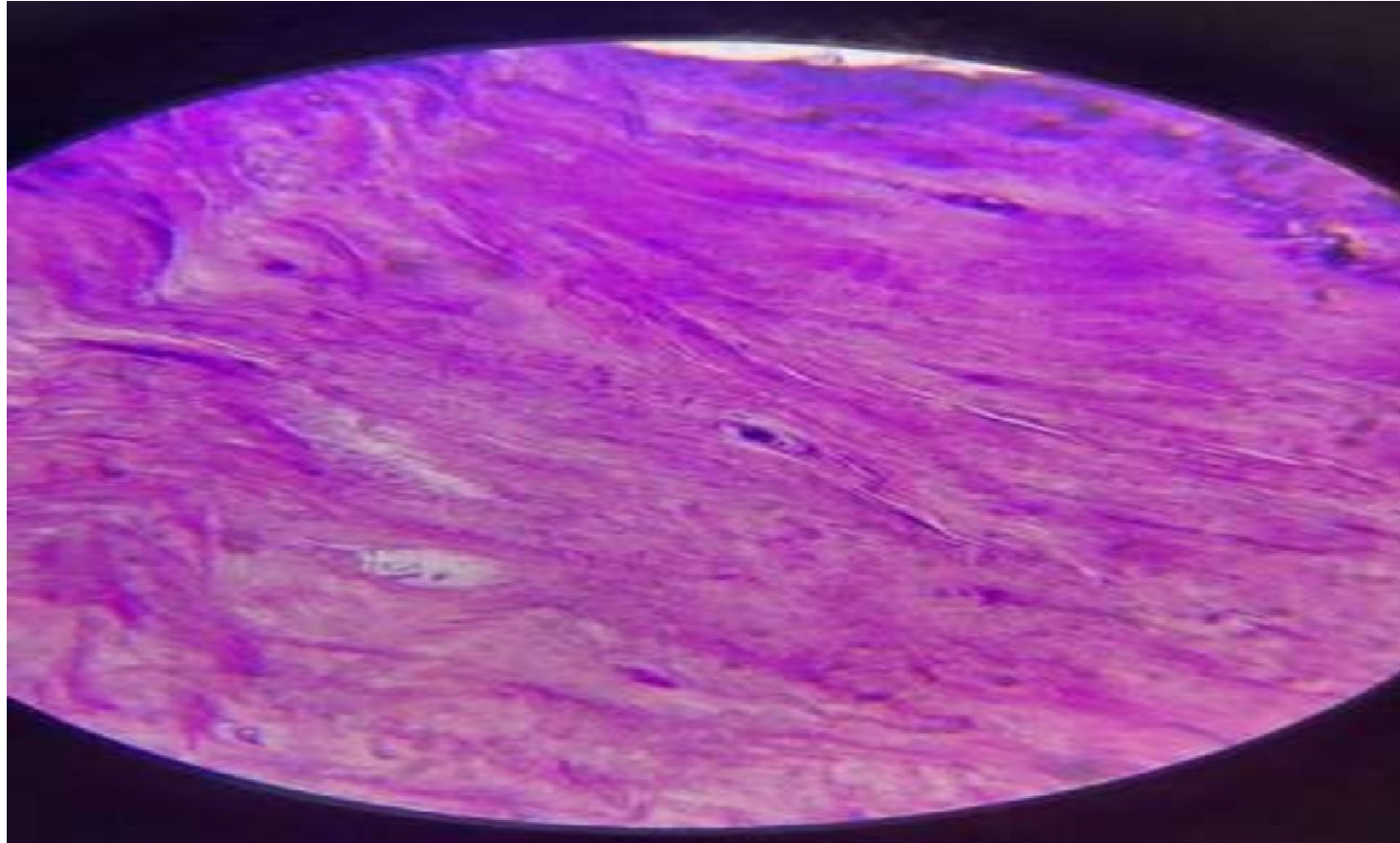

Fibro cartilage connective tissue

Any questions?

*Thank
You*