



Special Radiological Procedures Of The Head ,Breast And Respiratory System

Methods Of Imaging Of The Breast & Mammary Glands

Sawa University

جامعة ساوة الاهلية

College of health and medical techniques

كلية التقنيات الصحية والطبية

Department of Radiology Tech.

قسم تقنيات الاشعة والسونار

. 3 Stage

المرحلة 3

محاضرة رقم 7.

الجانب النظري

Lecture No. 7.

Theoretical

تدريسي المادة : م.م خيرات رحيم لهمود

Methods of imaging the Breast

- **Mammography**
- **Ultrasonography**
- **MRI**

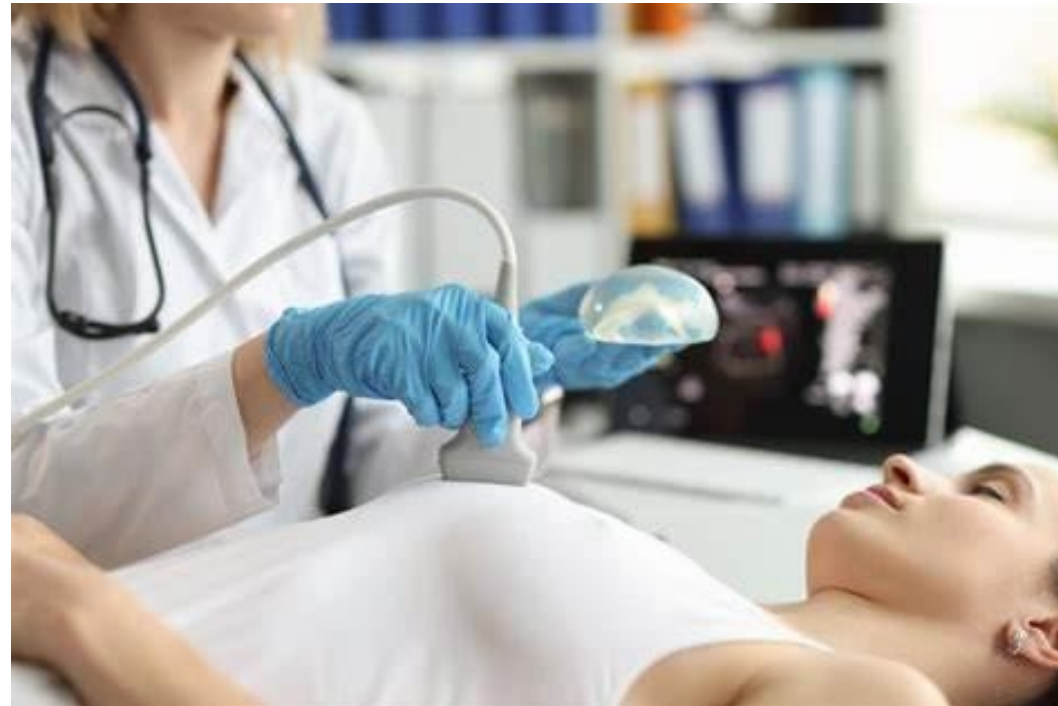

Anatomy of the Breast

BREAST CYST



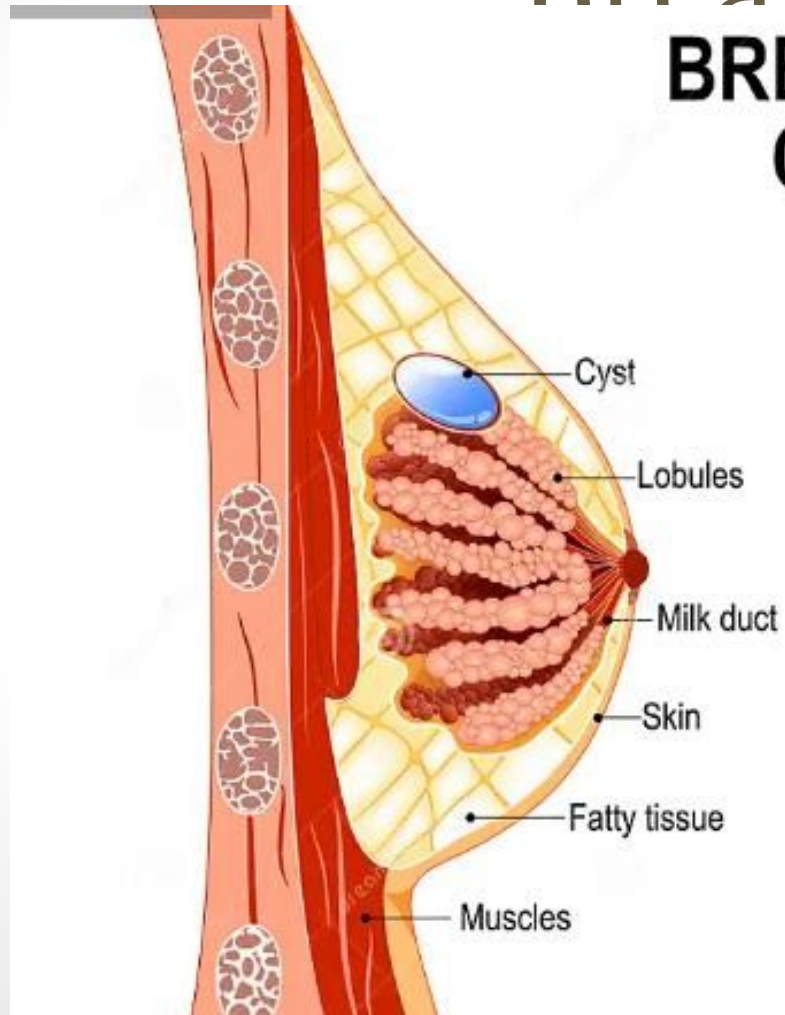

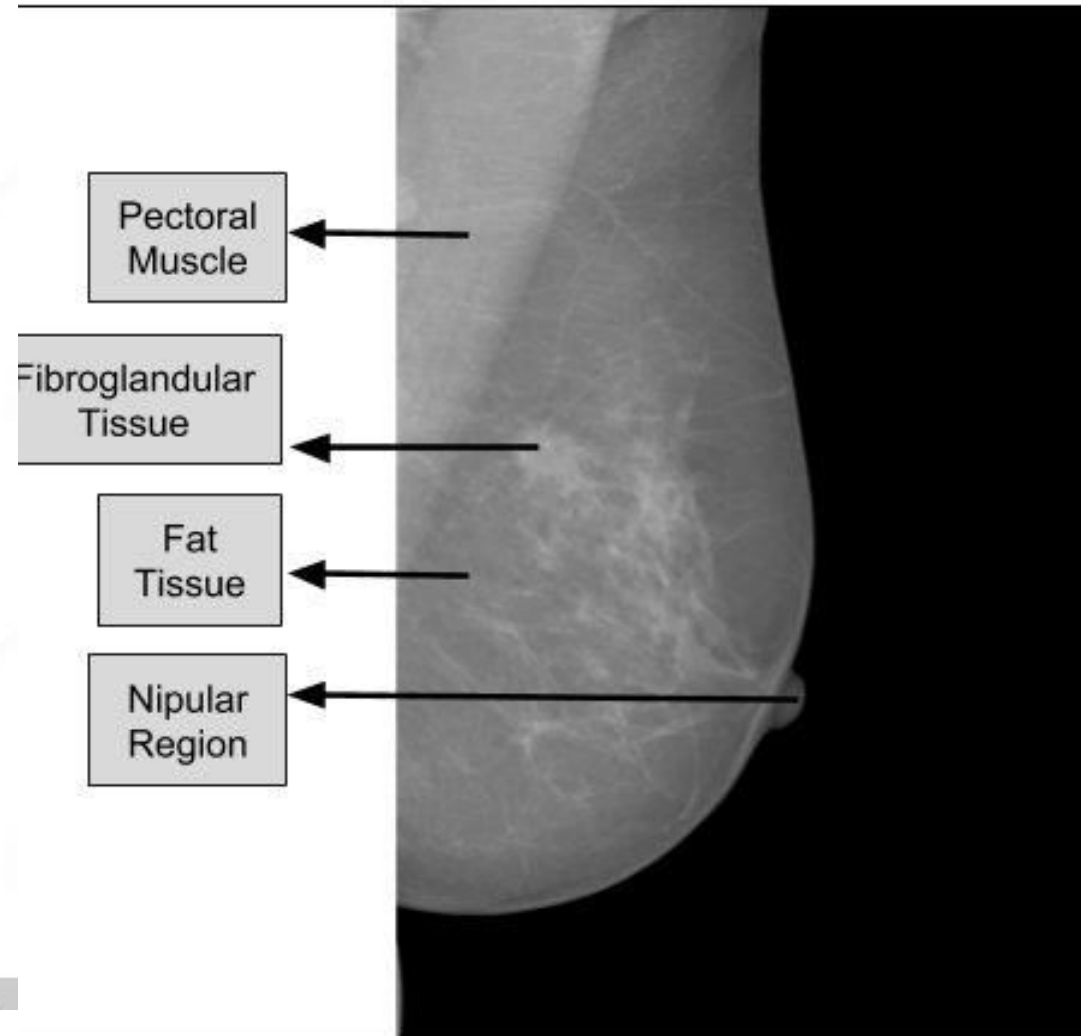

How Mammography is Performed



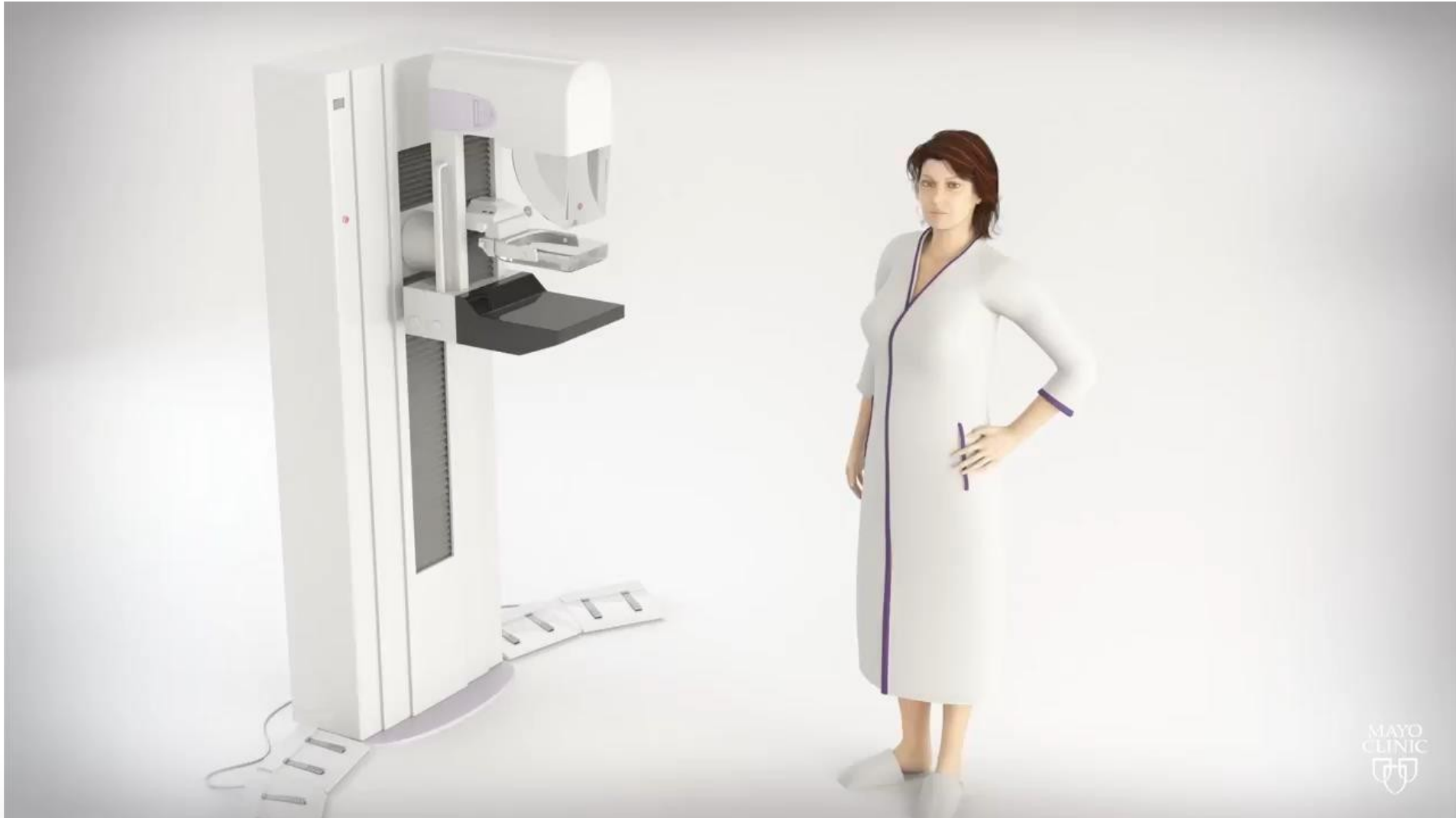

- Mammograms involve a very small amount of radiation exposure. The American Cancer Society (ACS) notes that the dose of radiation people receive during a screening mammogram is about the same amount of radiation people get from their natural surroundings (background radiation) in an average three-month period.



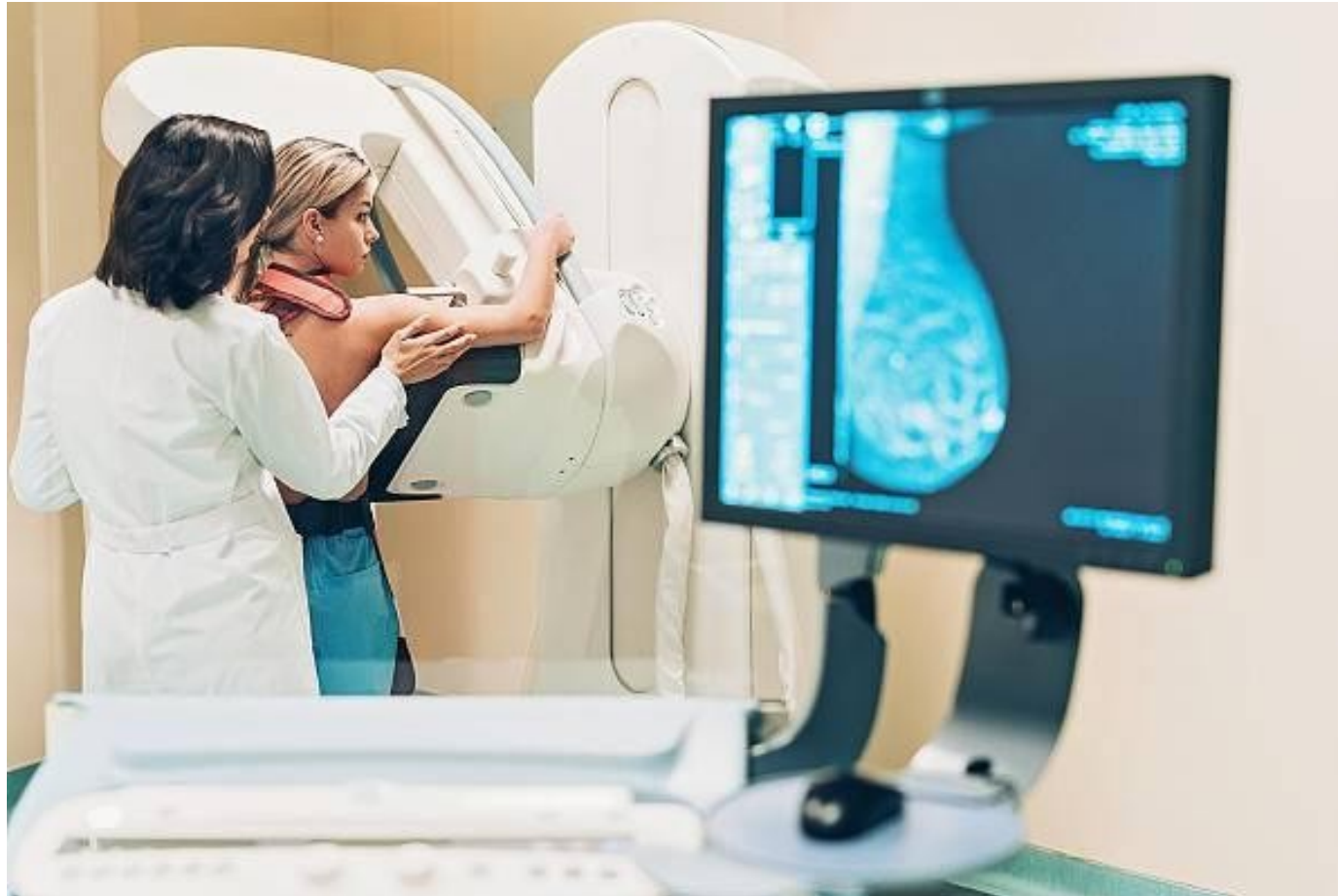

- Mammograms can detect changes in breast tissue up to two years before they can be felt by a woman or her physician

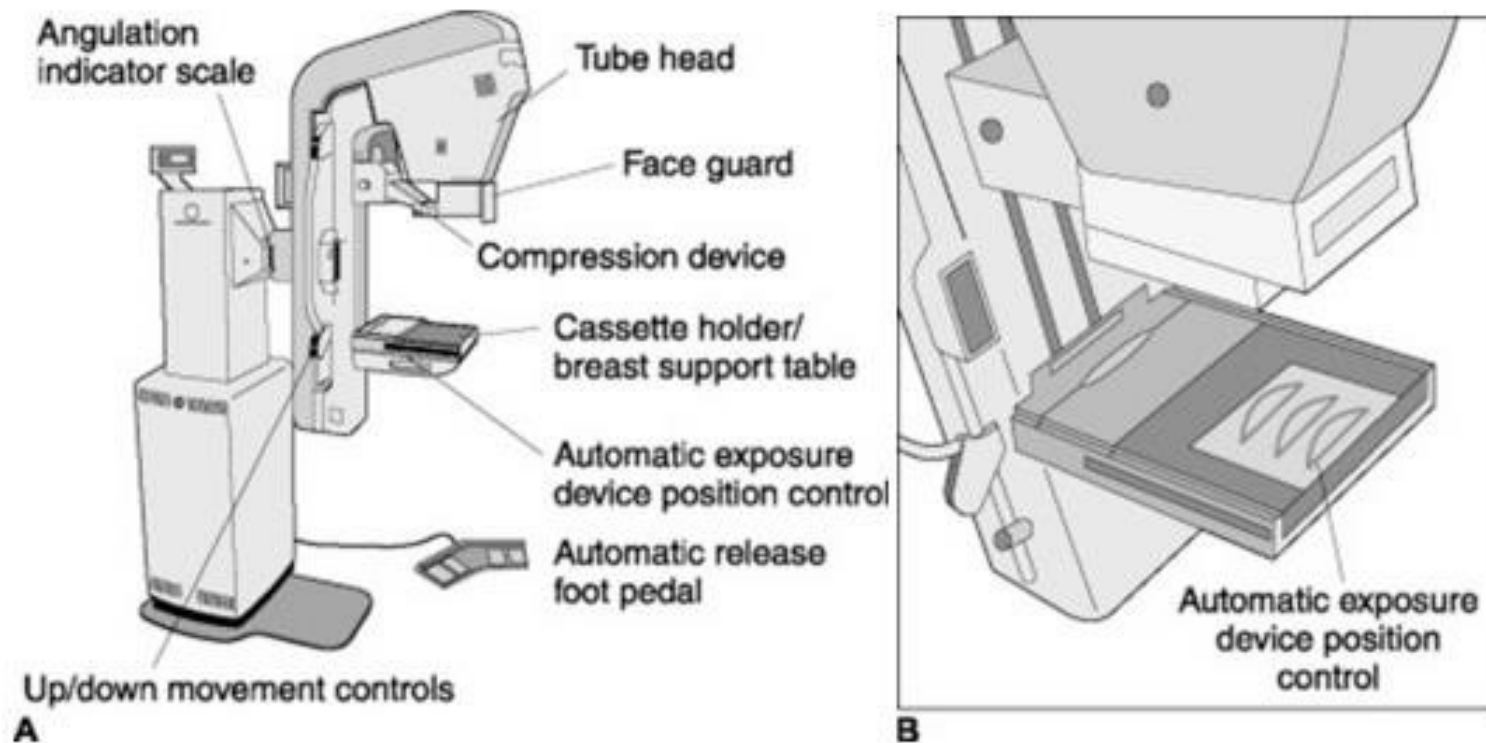

Figure 15.5 A A mammography unit. B A mammography X-ray unit showing position of automatic exposure control (AEC)

X-ray tube in mammography





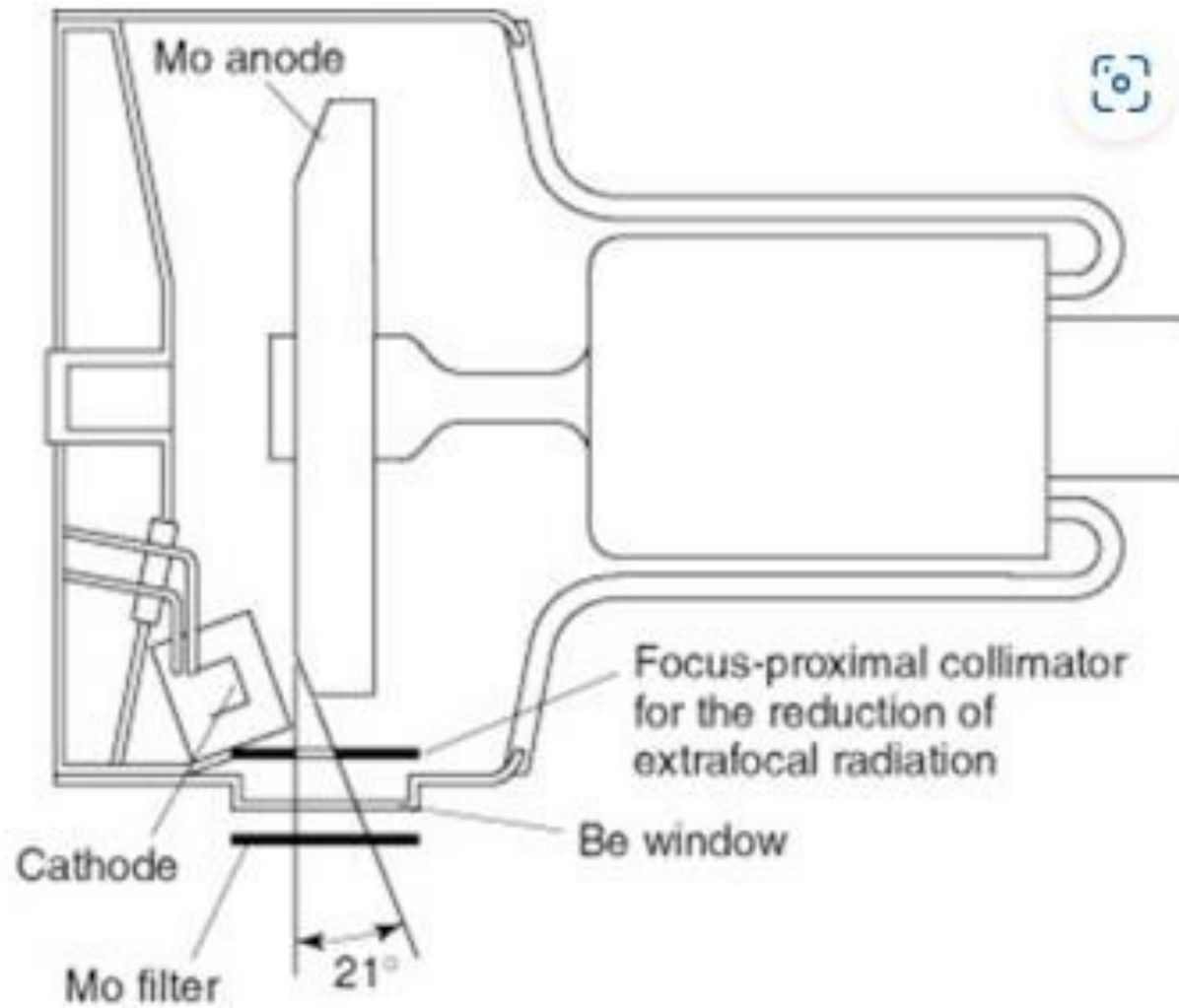

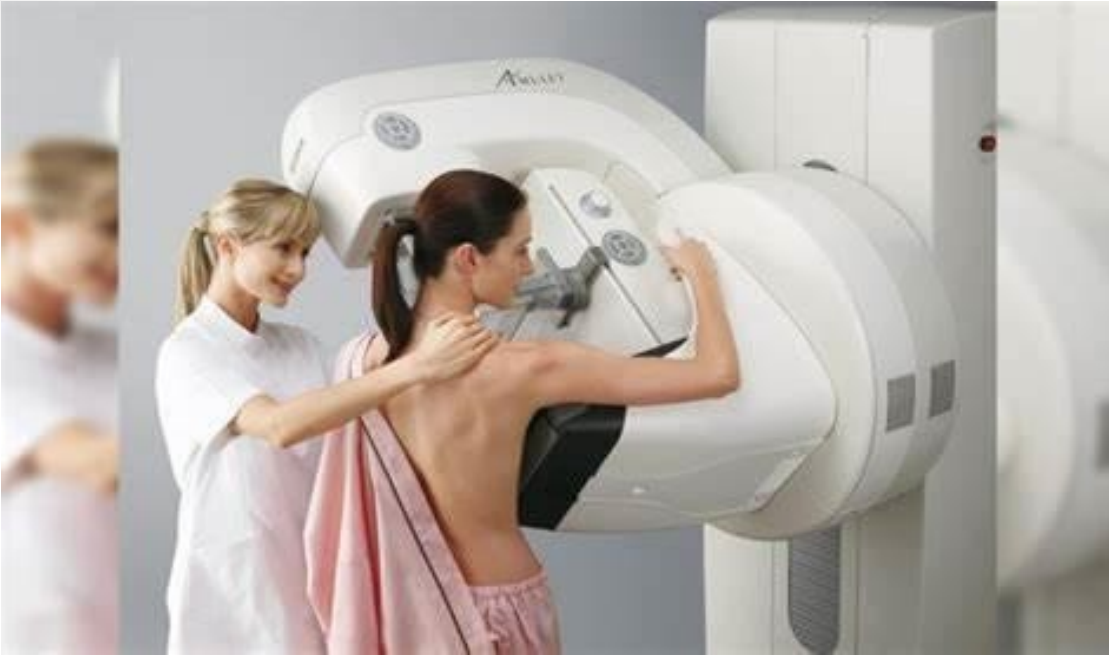

In mammography, compression of the breast is performed to reduce its thickness. By doing so, the following benefits are achieved:

improved subject contrast (by reducing scattered radiation)

improved density uniformity

improved visualization of breast tissue near wall (by spreading out

superimposed anatomy

decreased radiation dose

decreased blurring (by reducing motion artifact)

Compression is performed using compression a component of

mammographic unit, which can vary in size and function. the

Breast Projections

Projections

- **Craniocaudal (CC) View:** The X-ray beam travels from the top (cranial) to the bottom (caudal) of the breast. This view captures the anterior, central, medial, and posteromedial portions of the breast

Adequate craniocaudal (CC) views
all glandular tissue identified

nipple in profile

nipple in the midline of image

length of posterior nipple line (PNL)
within 1 cm in size.

images symmetric



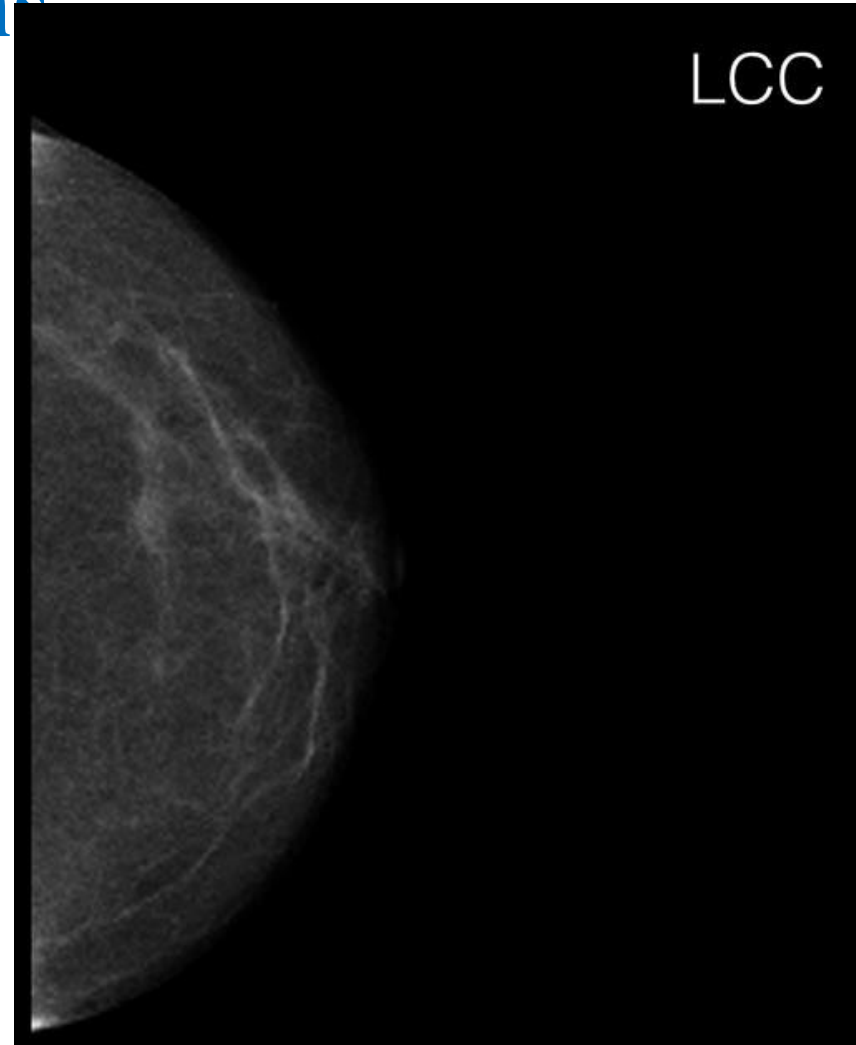

Breast Projections

- **Mediolateral Oblique (MLO) View**

The X-ray beam travels from the medial (middle) to the lateral (side) part of the breast at an angle of 30° to 60°. This view captures the posterior, upper-outer quadrant, axillary tail, and lower-inner quadrant

- **Adequate mediolateral oblique (MLO) views**

- pectoral shadow is seen down to the level of the nipple.
- inframammary fold is well seen
- nipple in profile
- length of posterior nipple line (PNL) within 1 cm in size (cf. PNL on CC)
- images symmetric



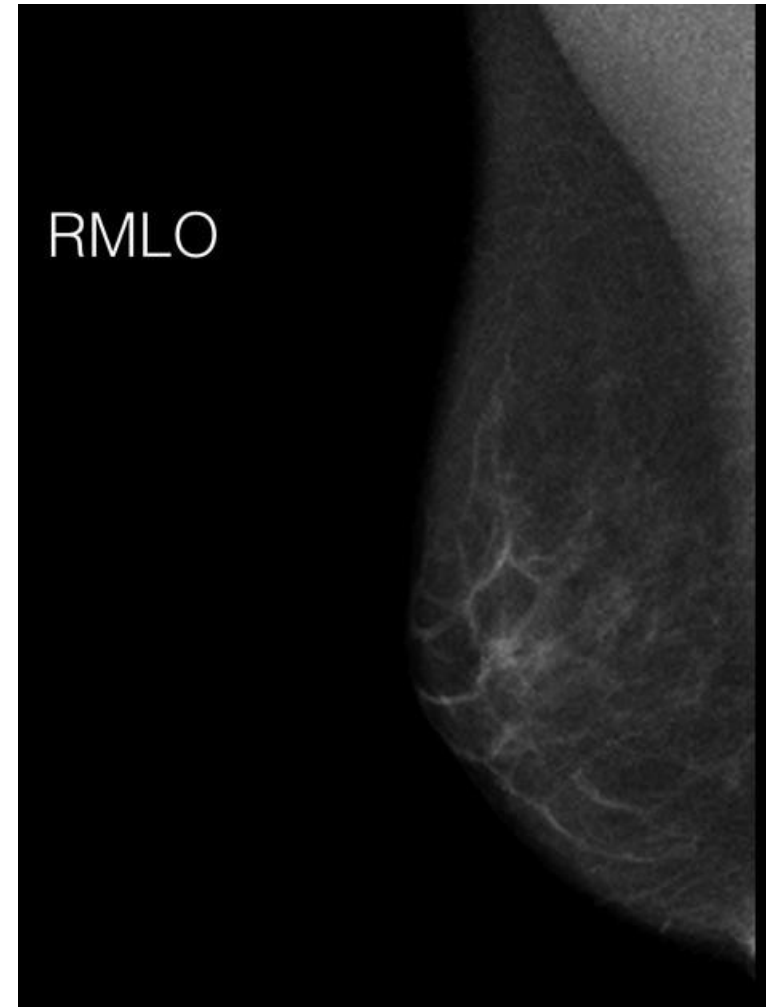

Air gap technique (mammography)

A magnification view in [mammography](#) is performed to evaluate and count [microcalcifications](#) and their extension (as well as the assessment of the borders and the tissue structures of a suspicious area or a mass) by using a magnification device which brings the breast away from the film plate and closer to the x-ray source. This allows the acquisition of magnified images (1.5x to 2x magnification) of the region of interest.

For magnification views, the breast support table is above the film to give magnification factors of around 1.8. In this case the large air gap between the breast and the film works to reduce scatter and so no grid is needed.



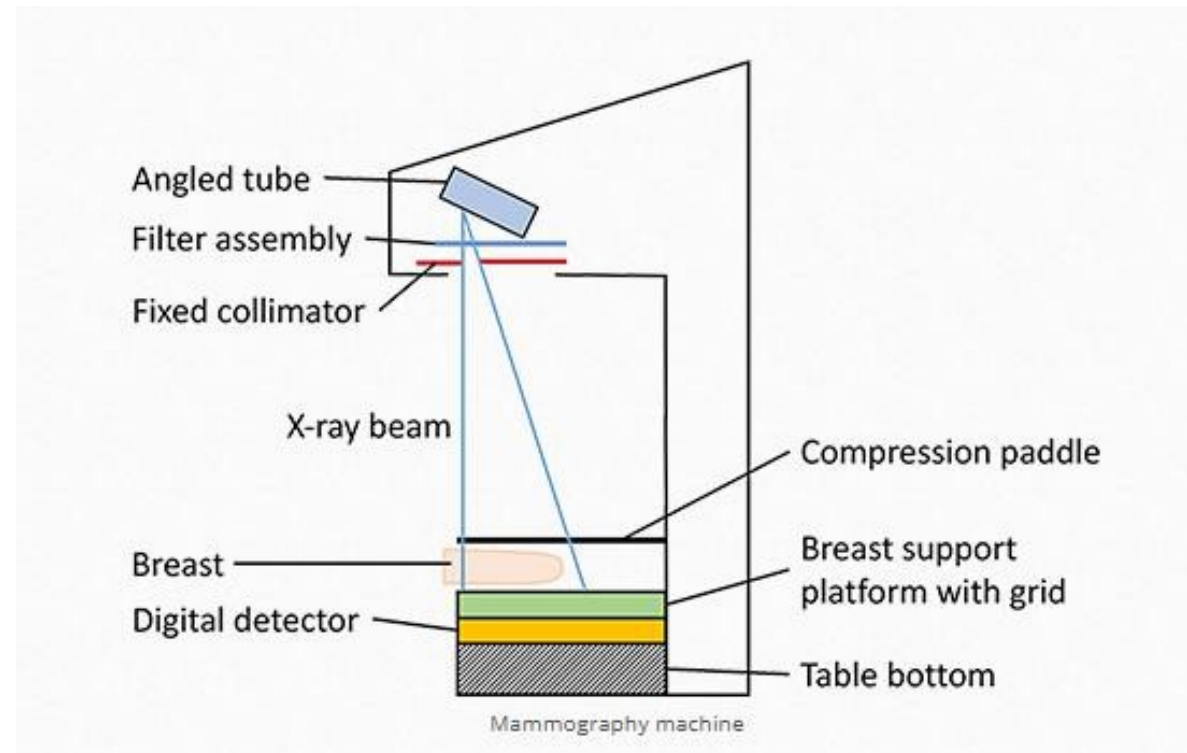

Inframammary fold

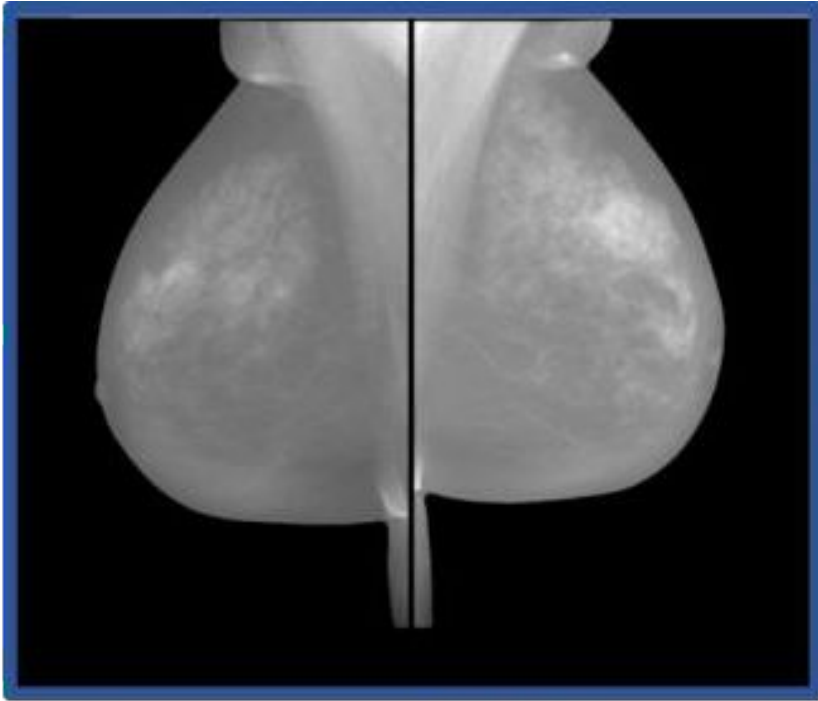

Inframammary fold obscured

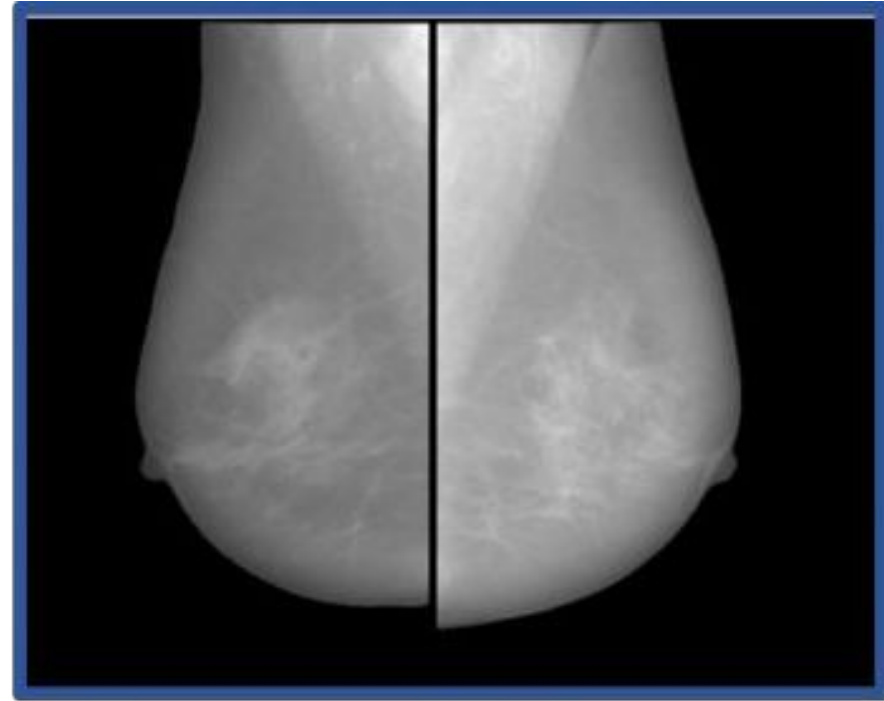

Inframammary fold not present

Posterior nipple line PNL



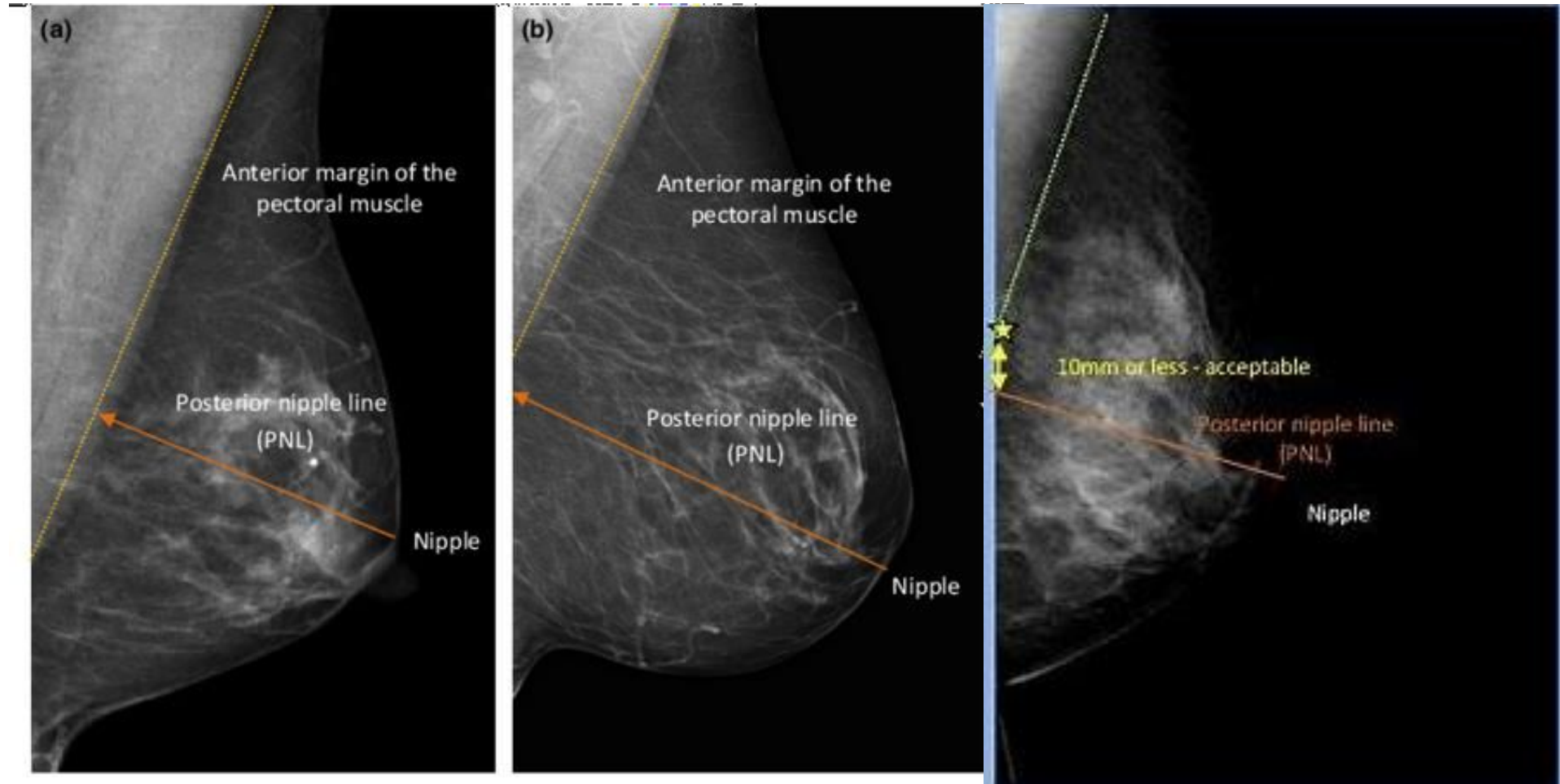

Conditions that may be identified on mammography



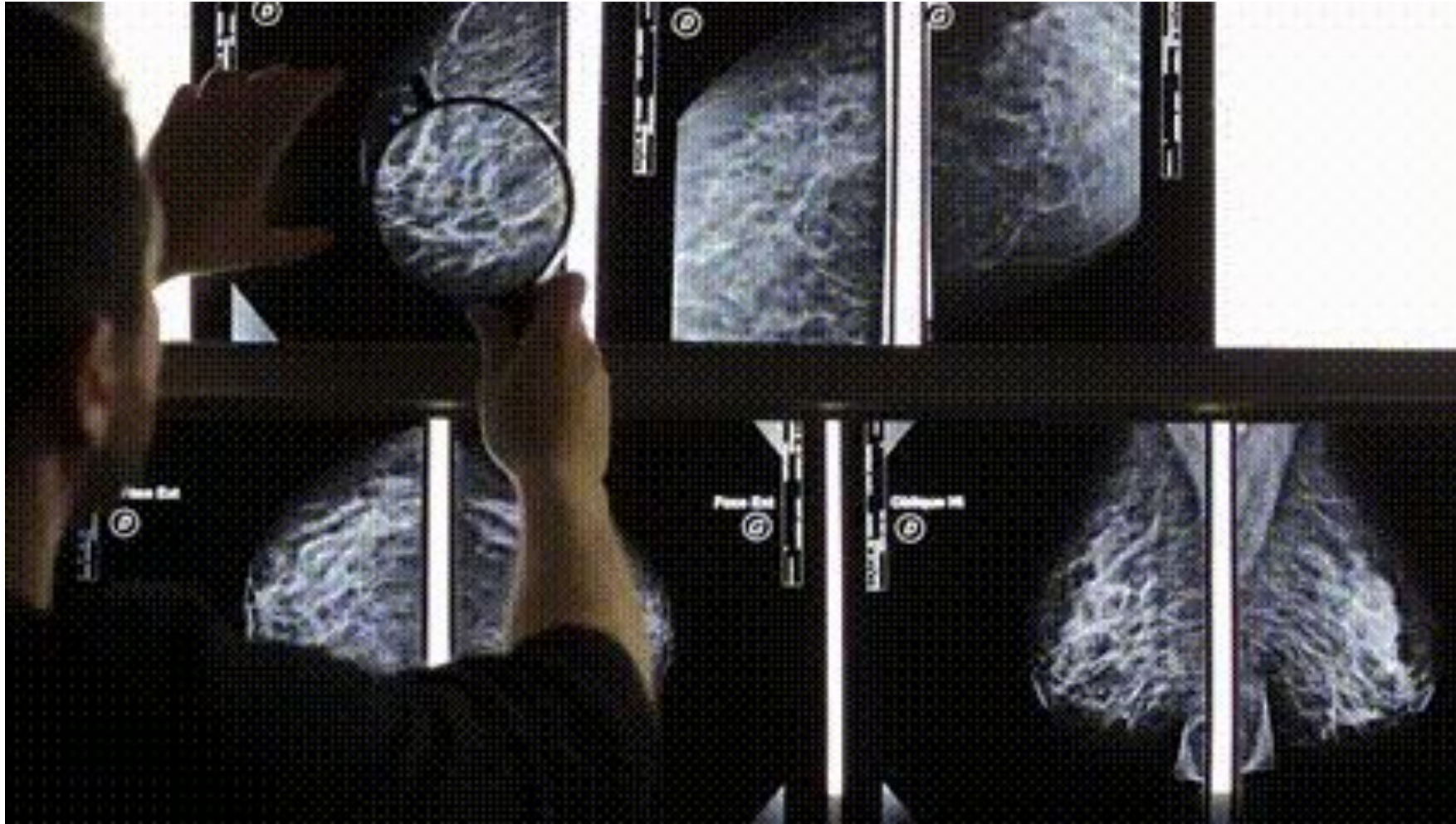

CALCIFICATION DISTRIBUTION



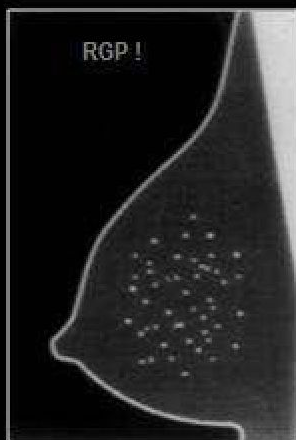

Diffuse



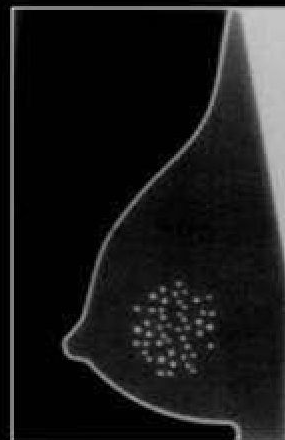

Regional



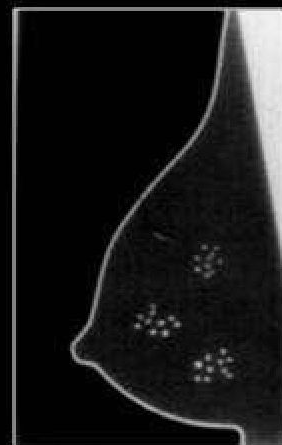

In groups



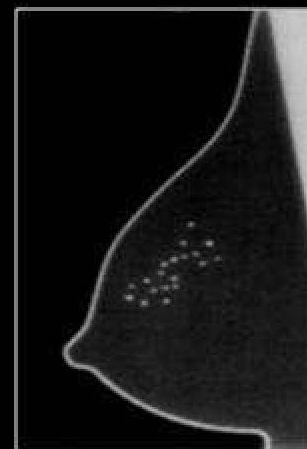

Segmentary



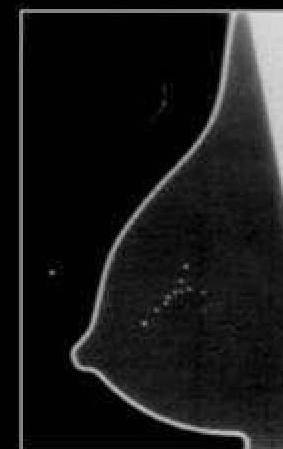

Linear

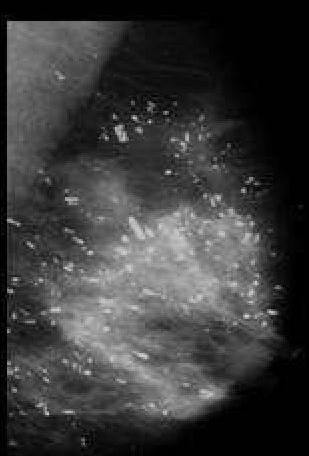

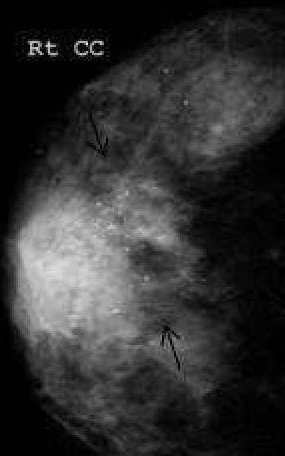

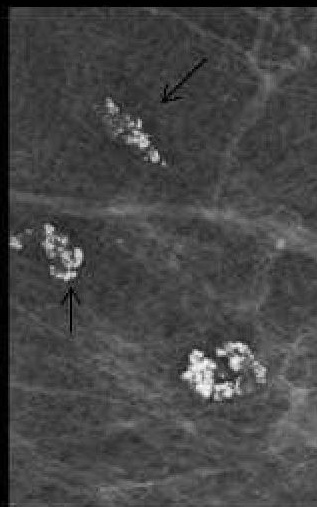

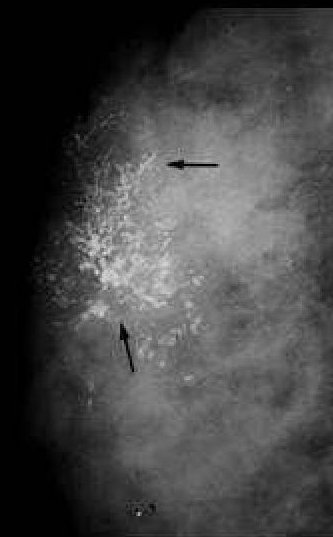

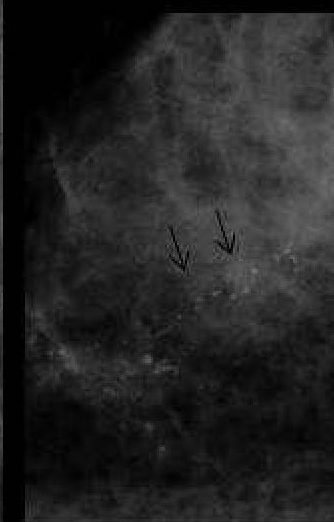

Malignant

- [inflammatory breast cancer](#): one of the most concerning causes of skin thickening: this usually gives diffuse skin thickening
- [locally invasive breast cancer](#): tends to give focal skin thickening
- lymphatic obstruction of metastatic axillary nodes
- certain [metastases to the breast](#)
- [breast lymphoma](#)

Benign

- infection: [mastitis](#)
- conditions causing fluid build up in the breast: tends to be bilateral although at times can be asymmetrical if the patient has been lying on a particular side prior to the mammogram
 - [cardiac failure](#)
 - [renal failure](#)
 - [hypoalbuminemia](#)
- trauma to the breast
 - [mammary fat necrosis](#)
 - burns to the skin overlying the breast with scarring
- [chronic graft-versus-host disease \(GVHD\)](#) ²
- [breast irradiation](#): tends to be most prominent around 6 months after irradiation
- certain dermatological conditions
 - [pseudoxanthoma elasticum](#) ⁶

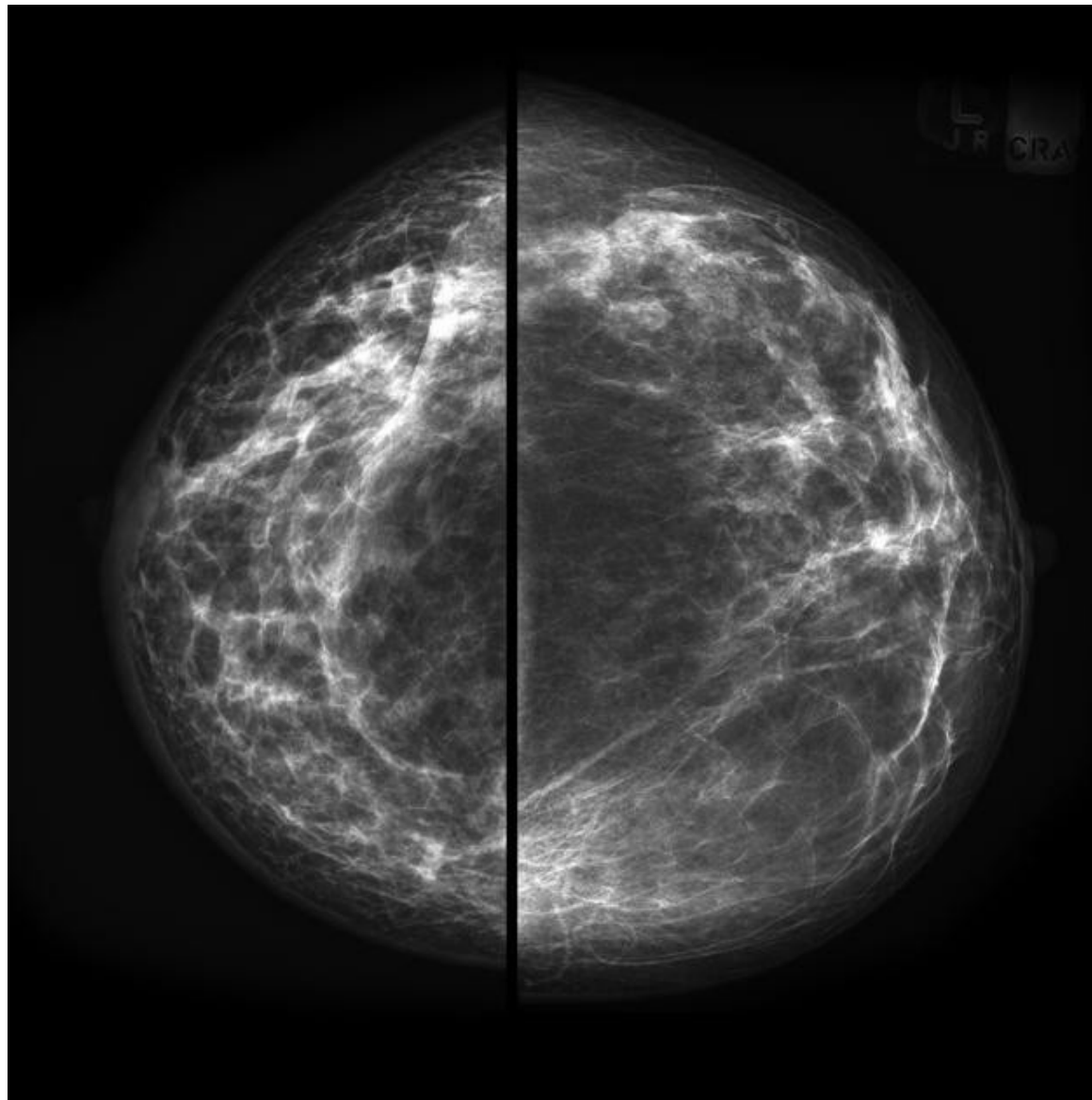

[Radiotherapy changes - breast](#)



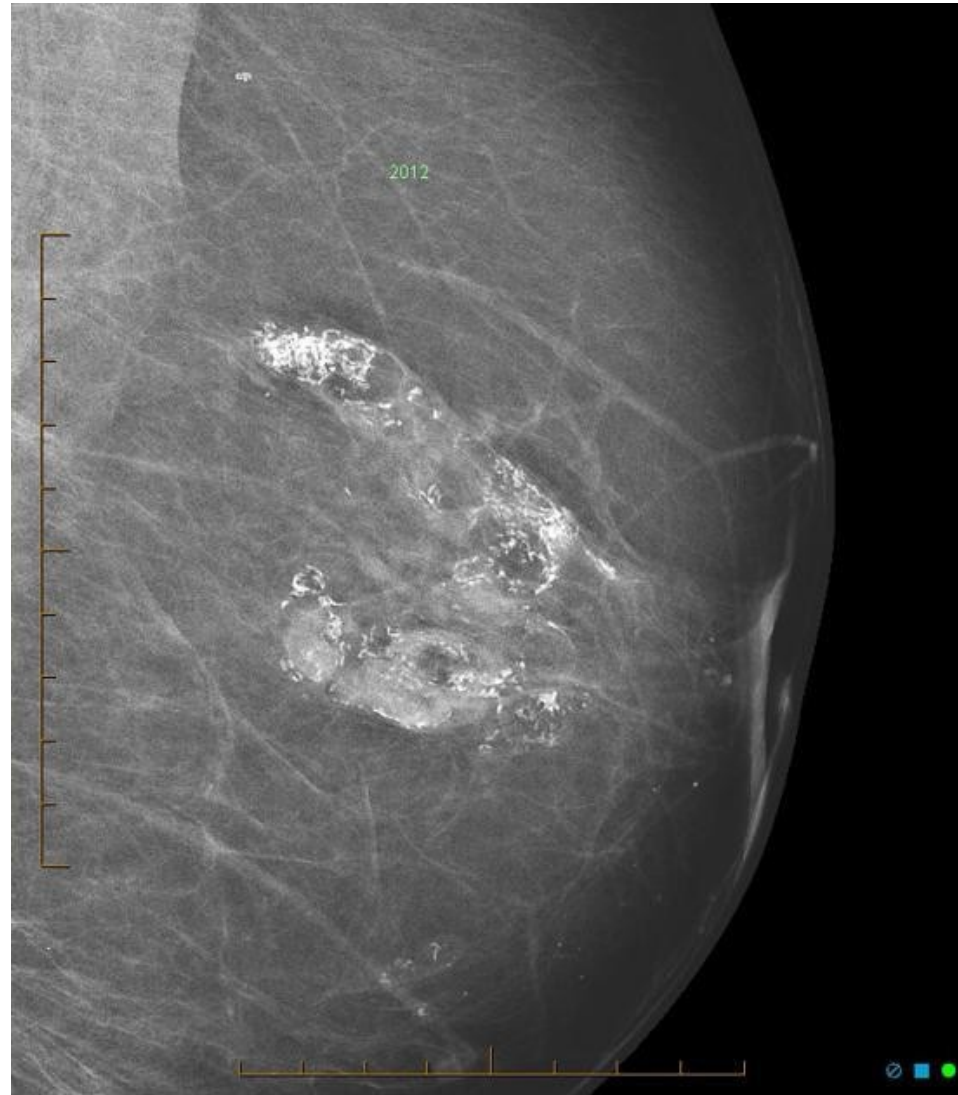

**Fat necrosis -
breast**

MRI Breast scan



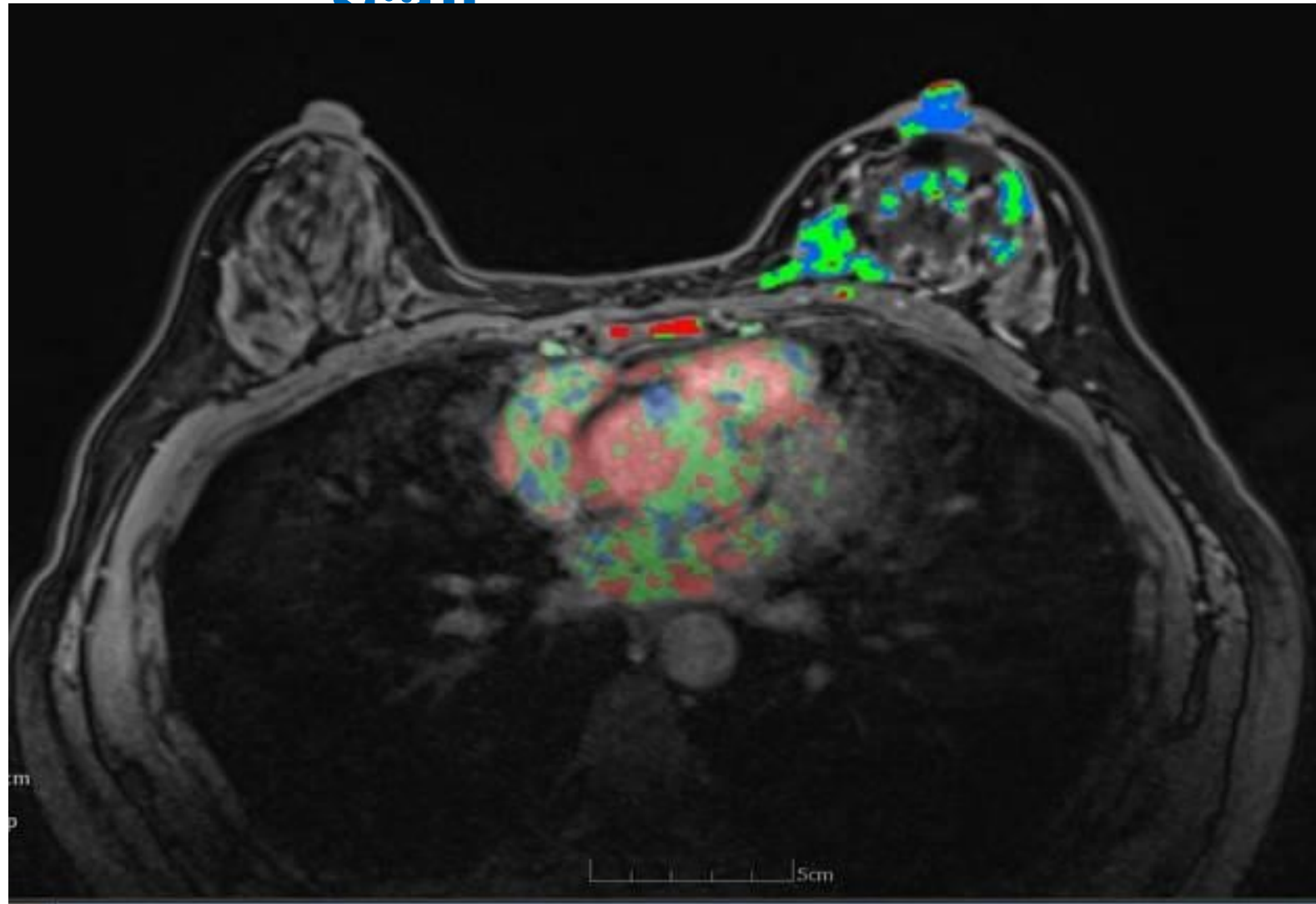

BREAST MRI

Abigail Meier
BREAST CARE COORDINATOR



Breast MRI

Practical points MRI

- breast MRI is better than clinical assessment, mammogram, and ultrasound in correlation with pathology; pretreatment MRI should be performed and compared with MRI done after neoadjuvant chemotherapy, this is particularly useful to monitor response to neoadjuvant chemotherapy allowing to identify non-responders early and to delineate the residual tumor after neoadjuvant chemotherapy to determine the appropriate extent of surgical excision ¹⁵
- in patients with a personal history of breast cancer, MRI sensitivity ranges from 80–100%, whereas mammography sensitivity ranges from 0–53%; specificities for MRI screening in this population are relatively high but still lower than for mammography ¹⁶
- MRI performed in extremely dense breasts has an additional cancer detection of 3.6% in patients with negative mammography ^{ref}

How breast MRI is

- 1 Breast coil **preformed**
- 2 Removing all mechanical, electrical, or magnetical devices
- 3 Caudocranially (feet-first) 4-Prone position 5-there is always a possibility for IV injection



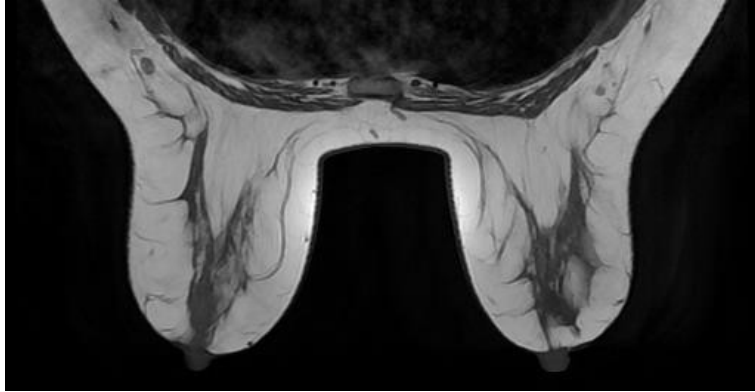

AXIAL T1



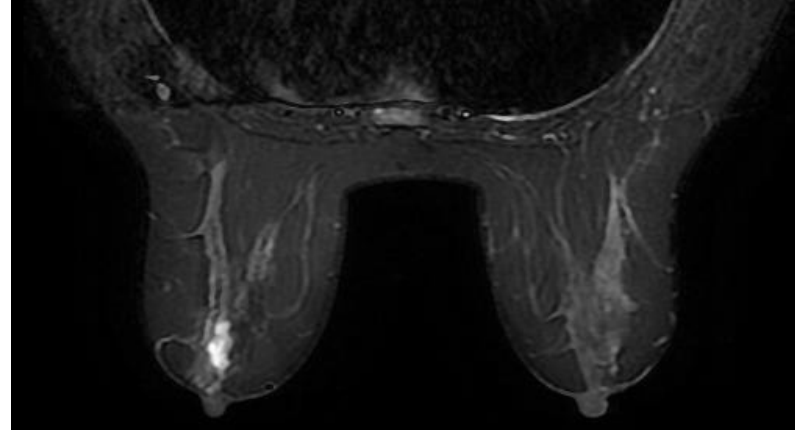

AXIAL T2 FAT
SAT



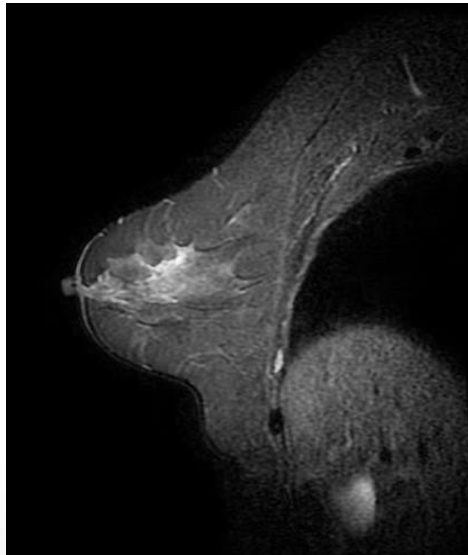

Sagittal T2 FAT SAT

Breast MRI enhancement curves

Following administration of gadolinium, there can be three possible **enhancement (time intensity) kinetic curves** for a lesion on [breast MRI](#) (these are also applied in other organs such as prostate MRI). These are sometimes termed the **Kuhl enhancement curves**.

- **type I curve:** progressive or persistent enhancement pattern
 - typically shows a continuous increase in signal intensity throughout time
 - usually considered benign with only a small proportion of (~9%) of malignant lesions having this pattern
- **[type II curve:](#)** plateau pattern
 - initial uptake followed by the plateau phase towards the latter part of the study
 - considered concerning for malignancy
- **type III curve:** washout pattern
 - has a relatively rapid uptake shows reduction in enhancement towards the latter part of the study
 - considered strongly suggestive of malignancy

type I curve

- T1 C+ FAT

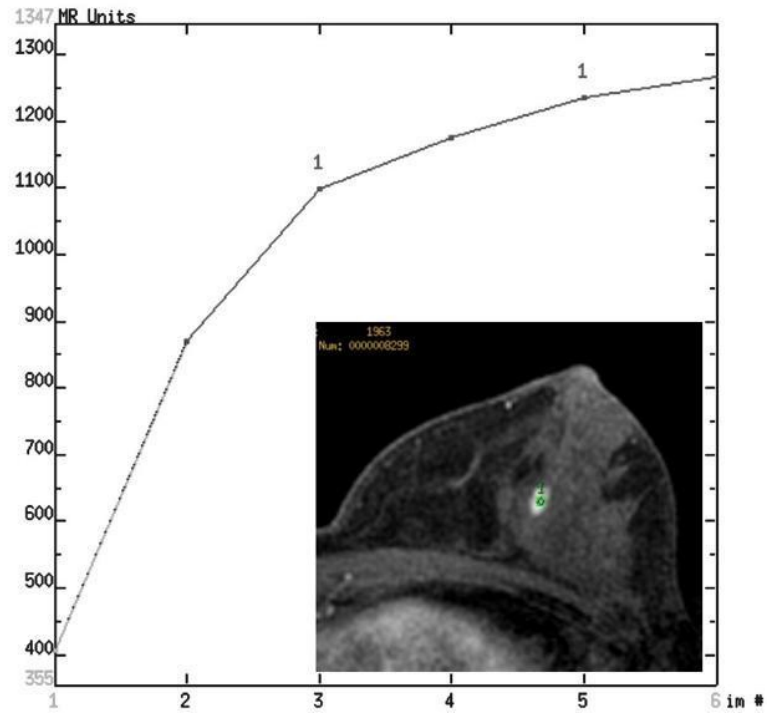

T2 AXIAL



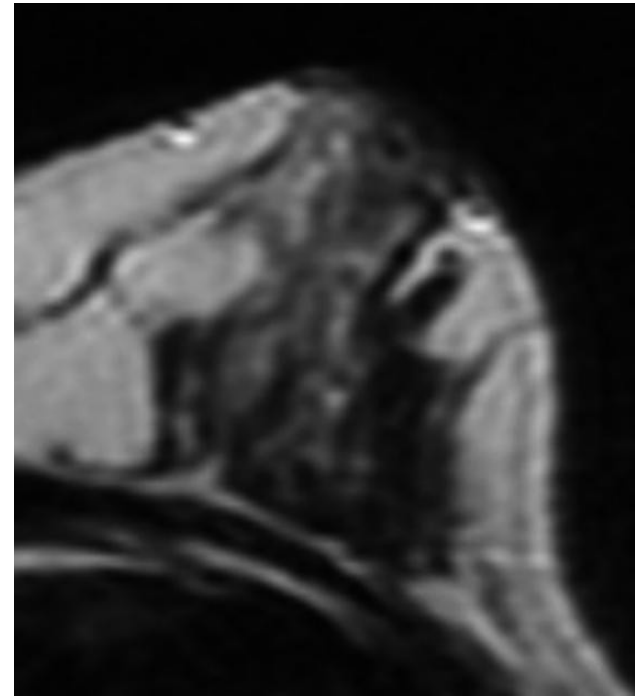

Breast fibroadenoma

NORMAL BREAST MRI



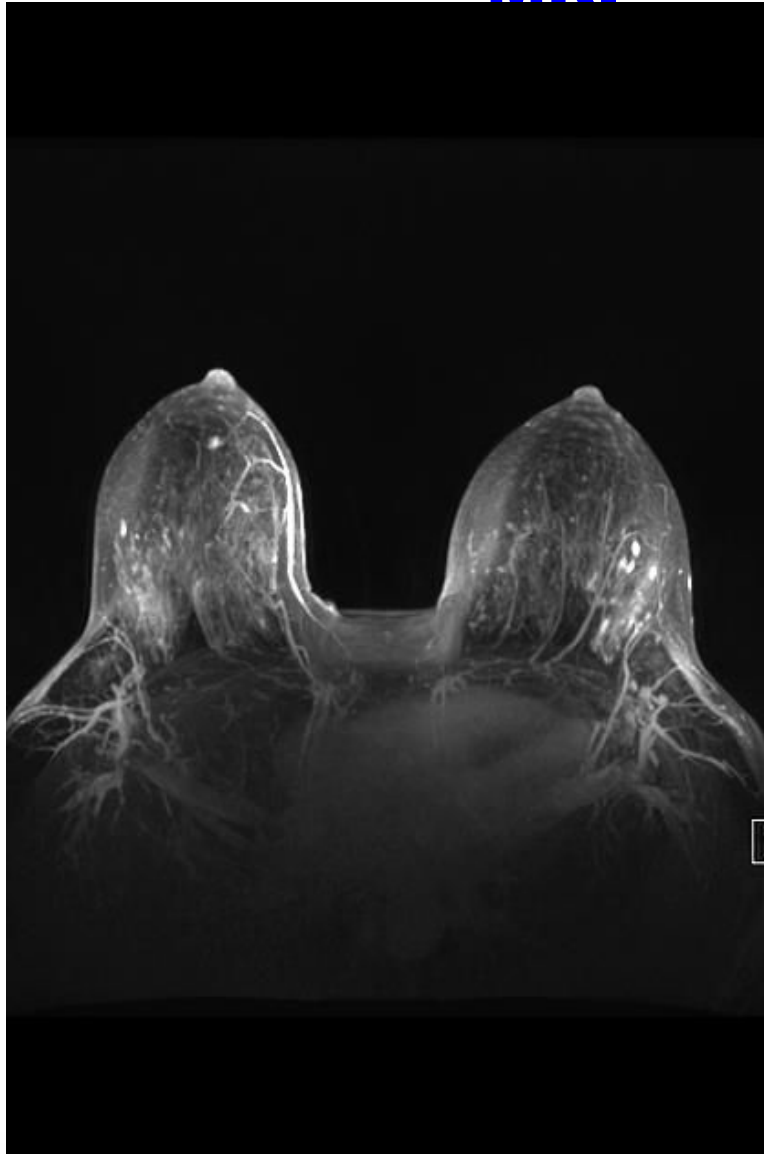

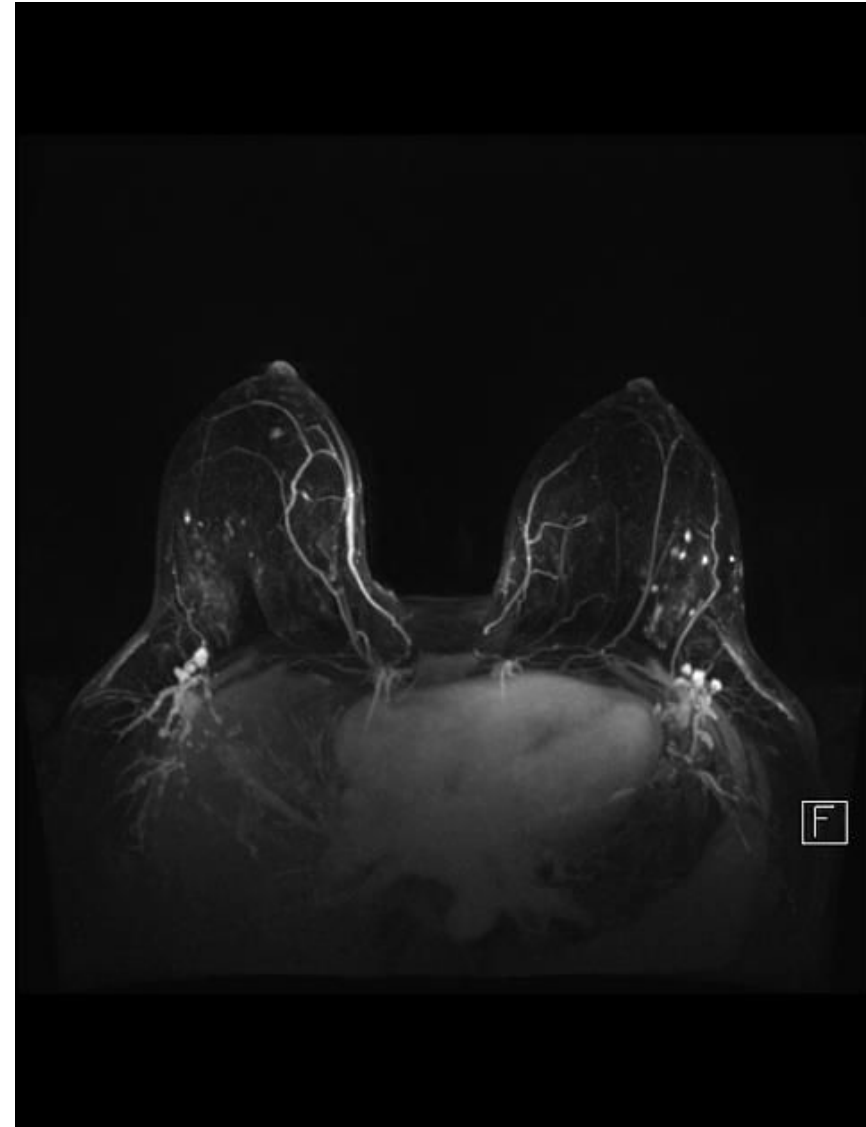

**Axial
MIPS**

Any questions?

*Thank
You*